## COLON & RECTUM

Vinod A. Winston, M.D. Department of Surgery vwinston@lumc.edu

## **Topics**

- Basic Anatomy
- Lower GI bleeding
- Diverticular disease
- Colon & Rectal Carcinoma
- Anal Cancer
- Large Bowel Obstruction
- Inflammatory Bowel Disease CD, UC

#### ARTERIAL SUPPLY OF COLON & RECTUM

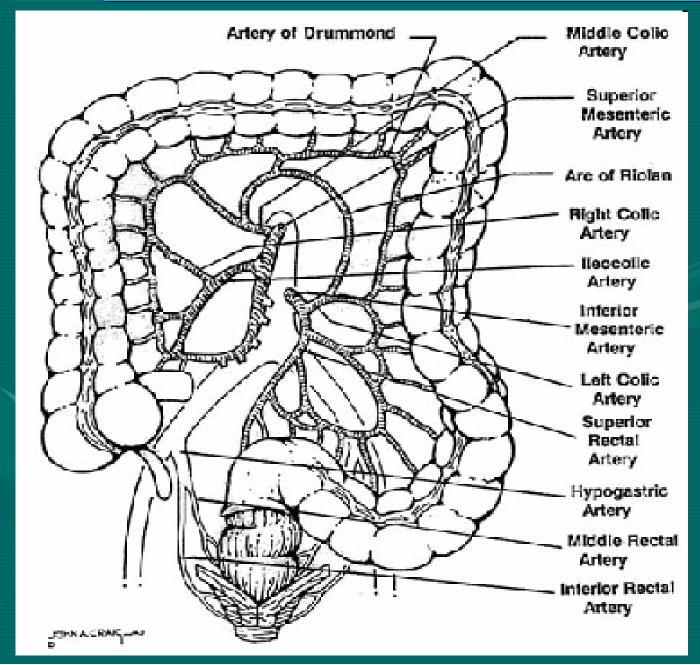

- The marginal
  artery of
  Drummond
  brings blood to
  the left colon if
  inferior
  mesenteric
  artery is ligated
- Arc of Riolan
   (meandering
   artery) is another
   anastomosis
   between the
   middle colic &
   the left colic
   arteries (not
   present always)

### LYMPHATIC DRAINAGE OF COLON & RECTUM

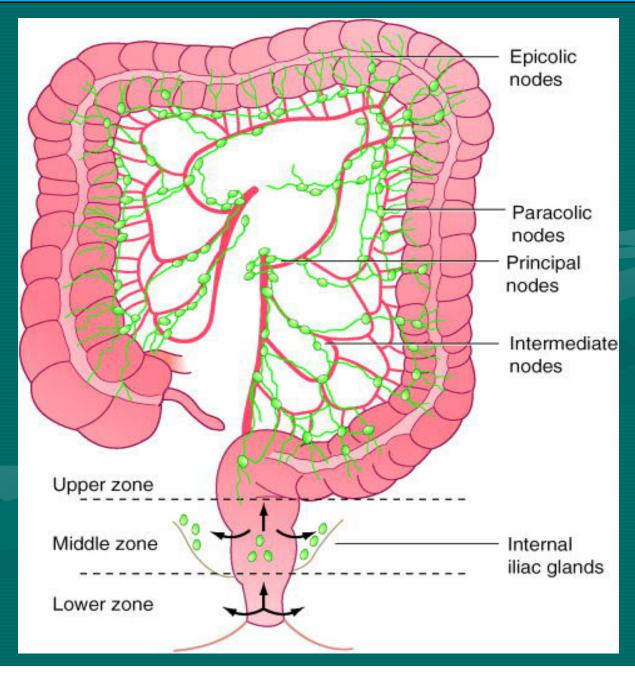

#### LYMPHATIC DRAINAGE OF RECTUM & ANAL CANAL

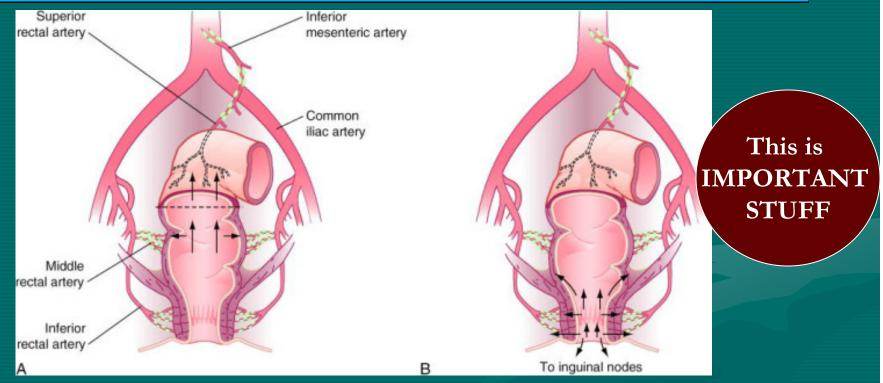

Upper two-third of rectum : Sup Rectal nodes → Inferior mesenteric nodes

Lower one-third of rectum : Sup Rectal nodes → Inferior mesenteric nodes

AND Internal iliac nodes (along middle rectal vessels)

Anal canal <u>above</u> dentate line : Sup rectal nodes → Inferior mesenteric nodes

**AND** Internal iliac nodes laterally

Anal canal below dentate line: Inguinal nodes *primarily* 

(can go to internal iliac or superior rectal nodes)

### ARTERIAL SUPPLY OF COLON

#### Cross sectional anatomy

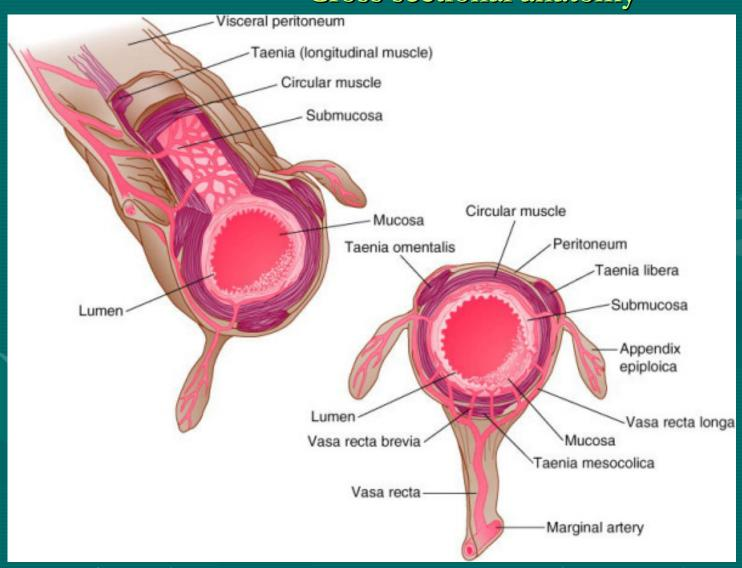

*Note:* 

The vasa recta brevia run subserosally in the wall and penetrate the circular muscle and run in the submucosa

Look at the vasa rectae penetrating the muscle

## OUR TOOLS

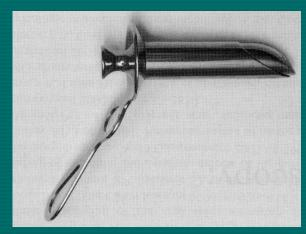





Rigid Proctoscope



Flexible Sigmoidoscope

Anoscope: view the anal canal, about 6-8 cm long

Proctoscope: view the rectum and distal sigmoid colon, about 20-22 cm long

Flexible Sigmoidoscope: can visualize the left colon, may be upto the splenic flexure

Colonoscope: view the entire colon and may be the distal terminal ileum

## LOWER GI BLEEDING

## LOWER GI BLEEDING (LGIB)

- LGIB ranges from trivial to massive, life-threatening blood loss
- Accounts for an estimated 20% of all major GI bleeds
- Annual incidence of LGIB requiring hospitalization is ~ 21 cases per 100,000 adults in the U.S
- Predominantly a <u>disease of the elderly</u>, with a > 200-fold increase from the 2<sup>nd</sup> to the 8<sup>th</sup> decade of life
- Mean age: 63 to 77 years
- <u>Majority have a self-limited illness</u> and an uncomplicated course
- About <u>half present with both hemodynamic instability</u> and a low hemoglobin and hematocrit
- Mortality rate: 2% to 4%

## **LOWER GI BLEEDING**

- LGIB is defined as bleeding emanating from a source distal to the ligament of Treitz
- LGIB can be
  - Acute
    - recent duration (arbitrarily defined as less than 3 days duration)
    - instability of vital signs
    - anemia
    - need for blood transfusion
  - Chronic
    - passage of blood per rectum over a period of several days or longer
    - implies intermittent or slow loss of blood
    - occult fecal blood (present with symptoms of anemia)
    - occasional episodes of melena or maroon stools
    - small quantities of visible blood per rectum

- Diverticulosis
- Vascular ectasia
- Anal pathology
  - e.g. hemorrhoids, fissure
- Neoplasia
- <u>Upper GI hemorrhage</u>
- Ischemic colitis
- Trauma
- Mesenteric ischemia
- Inflammatory bowel disease

- Infectious colitis
- Radiation colitis
- Dieulafoy's lesions
- Colonic ulcerations
- Rectal varices
- Aorto-enteric fistula
- Small bowel sources
  - e.g. Meckel's diverticulum
- Post-polypectomy

## **LOWER GIBLEED**

#### **ETIOLOGY**

- Colonic diverticulosis
  - most common source of massive LGIB (40% to 55%)
  - painless bleeding
  - ceases spontaneously in up to 90% of patients
  - bleeding tends to be more common from right colon diverticulosis (left colon has more diverticula)
- Rebleeding risk after an initial episode
  - 10% of patients in the first year
  - increases to 25% at 4 years
- Given the prevalence of colonic diverticulosis, and the fact that most episodes of hemorrhage tend to cease spontaneously, many episodes of lower GI bleed are attributed to colonic diverticulosis as a presumptive rather than a definitive diagnosis.

Note:
Massive LGIB
Painless bleed

### Angiodysplasias (arteriovenous malformations)

- responsible for 3% to 20% of cases of massive LGIB
- are small ectatic blood vessels in the submucosa of the gastrointestinal tract with thin overlying mucosa with superficial erosion
- increase in frequency with the age of the patient.
- may occur throughout the GI tract
- painless bleeding
- most common cause of bleeding from the small bowel in patients older than 50 years of age
- >50% of angiodysplasias are localized to the right colon, and bleeding from angiodysplasia correlates with this distribution
- may be associated with many medical conditions, including end-stage renal disease, aortic stenosis, von Willebrand's disease, and others

#### Note:

Massive LGIB **Painless** bleed

## Angiodysplasias (arteriovenous malformations)

- Colonoscopy is the most sensitive method to identify angiodysplasias
  - red, flat lesions about 2 to 10 mm in diameter
  - stellate or oval in shape
  - sharp or indistinct borders
  - can control bleeding with local injection of epinephrine or cautery
- On angiography
  - appear as a tuft of ectatic vessels
  - brisk, early venous filling (AV malformation)
  - slowly emptying veins
  - can control bleeding with angioembolization

## Colonic neoplasms

- includes adenomatous polyps, juvenile polyps, and carcinomas
- bleeding from these lesions are slow, characterized by occult
   bleeding and secondary anemia
- can bleed briskly, but **not common**
- Juvenile polyps are the second most common cause of hemorrhage in patients younger than the age of 20 years.

NEVER think of neoplasm as one of the top etiologies for massive GI bleed, but neoplasm can erode into a blood vessel and cause massive bleed

## Colitis

- Hemorrhage is rarely the presenting sign; rather, it develops in the course of the disease
- the cause is suspected based on the patient's history
- Up to 20% of cases of acute LGIB
- Most episodes of bleeding cease spontaneously or with specific therapy directed at the cause
- Causes
  - inflammatory bowel diseases (CD, UC)
  - infectious colitis (causes include Escherichia coli, typhoid, cytomegalovirus, and Clostridium difficile)
  - radiation colitis

### Vascular causes

- Vasculitides
  - polyarteritis nodosa, Wegener's granulomatosis, rheumatoid arthritis
  - associated with punctate ulceration of the colon and small bowel
- Colonic ischemia causes ischemic colitis
  - mucosal ulceration and friability may result in acute hemorrhage
  - often in the setting of acute abdominal pain and sepsis
- Acute mesenteric ischemia
  - severe abdominal pain, hematochezia
  - patient appears very sick, may be in shock, acidotic
  - preexisting vascular disease, arterial embolism risk, hypercoagulability
- Control of hemorrhage rarely is the major focus of therapy. Rather, restoration of visceral perfusion is the primary therapeutic objective

• Is due to <u>non-occlusive form of intestinal ischemia</u>, rarely due to occlusion of a major vessel



Related to low blood flow, (hence non-occlusive ischemia), this is a disease of the microscopic vasculature of the bowel.

- Eg: CHF, shock, sepsis, dehydration, vasoactive meds, vasopressors, mesenteric vein thrombosis, etc,...
- Can also be due to occlusion of a major mesenteric vessel or iatrogenic ligation (after aortic aneurysm repair), but rare



Most common area affected is the splenic flexure (and then the left colon), as it is at the periphery of both SMA & IMA blood supply

Most common in the elderly, especially who have atherosclerosis, diabetes, etc...
 but occasionally in the young

Any patient on hemodialysis **OR** s/p aorto-iliac surgery with abdominal pain, **THINK** of ischemic colitis

Any patient after cardiopulmonary bypass **OR** after MI with abdominal pain, **THINK** of acute mesenteric infarction or ischemic colitis

- <u>History</u> mild lower abdominal pain, bright red blood per rectum, diarrhea, mild fever.
- <u>Physical exam</u> varies from mild abdominal tenderness to peritonitis and septic shock
- Non-gangrenous type: (mild and moderate types)
  - majority of patients 85%
  - <u>usually transient</u> and resolves without sequelae.
  - ~10% of these patients, (i.e. moderate type) develop long-term complications, persistent segmental colitis and/or the <u>development of a stricture</u>.
  - the serosal surface of the colon appears normal
- Gangrenous type: (severe type)
  - approximately 15%
  - transmural ischemia causes gangrene of the bowel
- Diagnosis depends on a high index of suspicion

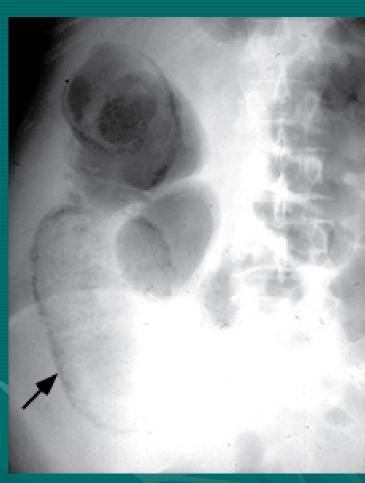

Plain film of the abdomen demonstrates air within the wall of the ascending colon (arrow)

pneumatosis intestinalis

#### Colonoscopy :

- edematous mucosa with or without patchy ulceration
- dark hemorrhagic mucosa with or without patchy ulceration

#### • Plain X-ray:

- dilated bowel
- "thumbprinting" of the involved colonic segment
- look for <u>free air</u>, <u>portal air</u>, <u>pneumatosis intestinalis</u>.

#### • CT scan:

thickening of the involved segment of colon

### • Arteriography:

- non-contributory as this
- is a disease of the microscopic vasculature

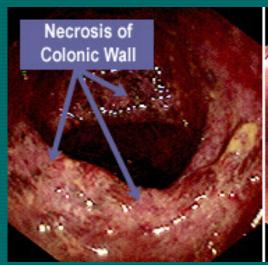

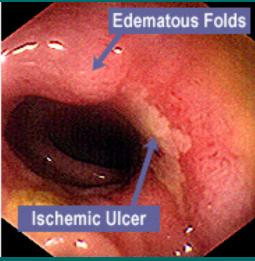

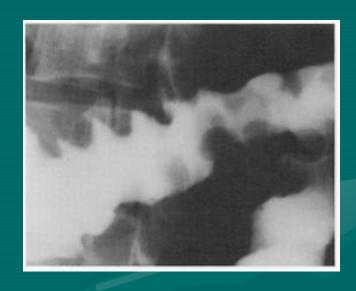

Endoscopy of ischemic colitis:

- continuous necrosis and mucosal friability (resembles ulcerative colitis) (*left panel*)
- discrete ulcers with surrounding edema may also be seen (right panel is a mild case)

**Thumbprinting** in acute ischemic colitis at the splenic flexure.

This may be seen in plain abdominal X-ray too.

#### **CAUTION**:

Insufflation of the colon or barium enema is dangerous when there is any inflammation or ischemia – high risk of perforation

- Mild and moderate types conservative supportive therapy
- Assess for hemodynamic instability, sepsis, peritoneal signs, co-morbid conditions
- Optimally hydrate, optimize hemodynamics, avoid vasopressors, address the predisposing factors
- NPO, IVF, antibiotics if indicated, serial abdominal exams
- Needs emergent laparotomy
  - Transmural ischemia
  - Peritonitis
  - Sepsis/septic shock
  - Worsening condition of the patient

Do resection of the diseased colon with proximal end colostomy

- Elective colon resection
  - Chronic disease
  - Stricture



## **Distinguishing Features**

## Colonic vs small bowel ischemia

Acute colonic ischemia	Acute mesenteric ischemia involving SB
90 percent of patients over age 60	Age varies with etiology of ischemia
Acute precipitating cause is rare	Acute precipitating cause is typical
Patients do not appear gravely ill	Patients appear gravely ill
Mild abdominal pain, tenderness present	Pain is usually severe, tenderness is not prominent early
Rectal bleeding, bloody diarrhea typical	Bleeding uncommon until very late
Colonoscopy is procedure of choice	Angiography indicated
Involves the IMA distribution (usually)	Involves the SMA distribution

## Anorectal pathology

- Hemorrhoids are usually noted on physical examination in more than half of patients with LGIB
- In only < 2% can the massive LGIB be attributed to these lesions
- Unless unequivocal signs of bleeding are evident on anoscopy, <u>always investigate for another source of LGI bleed</u>
- Patients with portal hypertension may develop massive hemorrhage from rectal varices
- Patients with HIV-associated thrombocytopenia can bleed from hemorrhoids

**VERY IMPORTANT** 

#### **Massive UGI Bleed**

- 10% to 15% of massive UGI bleeding present as lower GI bleeding
- ALWAYS differentiate an UGI Bleed from a LGI Bleed
- Simple diagnostic test to differentiate
  - Place an NG tube
  - A clear NG-tube aspirate **DOES NOT** rule out an upper GI source
  - Presence of bile makes an upper source of bleed unlikely
- EGD is indicated if there is any doubt



- Is the patient hemodynamically stable?
- If not, start resuscitation immediately
- Assess the severity of bleeding
  - Amount of blood lost
  - Syncope (10%)
  - Orthostatic changes (30%)
  - Frequency of bleed

### **LOWER GIBLEED**

#### INITIAL ASSESSMENT - History

- Assess the severity of bleeding
- Abdominal pain or recent diarrhea and fever may point to colitis, either infectious or ischemic
- Initial history should exclude less common causes
- Medications
  - Anticoagulants: warfarin, low-molecular-weight heparins
  - Platelet aggregation inhibitors : NSAID, Plavix
  - Others : digitalis (associated with mesenteric ischemia)
- Past medical history (CHF, HIV, CLD, etc...)
- Prior surgery
  - aortic surgery (possibility of ischemic colitis, aorto-enteric fistula)
- Patient age is relevant
- Prior bleeding episodes ?

Lot of patients (especially the elderly) are on multiple meds, hence do not forget to ask

## Causes of Lower GI Bleeding by age

Infants and children	Adolescents and young adults	Adults upto 60 years	Adults over 60 years
Meckel's	Meckel's	Diverticulosis	Diverticulosis
diverticulum	diverticulum	Inflammatory	Vascular ectasia
Polyps	Inflammatory	bowel disease	(angiodysplasia)
Ulcerative colitis	bowel disease	Polyps	Malignancy
Duplications	Polyps	Malignancy	Ischemic colitis
		Congenital AV	Polyps
		malformations	

#### Less frequent causes not specific for any groups:

Infectious diarrheas (amebiasis, shigellosis), drug induced ulcers, vascular lesions, vascular tumors, varices, coagulopathies

### **LOWER GI BLEED**

#### INITIAL ASSESSMENT - Physical examination

- Check vital signs shock (20%)
- Check orthostatic vital signs if without overt shock
- Examine for
  - scars from previous abdominal incisions
  - presence of abdominal masses
  - skin and oral lesions suggestive of polyposis syndromes
  - stigmata of cirrhosis (bleeding from esophageal varices)
- Rectal examination to identify
  - any anorectal pathology (tumors, ulcers, polyps, fissure, etc...)
  - color of the rectal contents
  - presence of formed stool or blood clot
- Anoscopic/proctoscopic examination
  - any anorectal pathology (tumors, ulcers, polyps, etc...)
  - hemorrhage from local pathology (eg: hemorrhoids) or proximal pathology

## LOWER GI BLEED

## INITIAL ASSESSMENT - Laboratory Evaluation

- CBC (with platelet count)
- PT/PTT/INR
- Creatinine & BUN
  - assess baseline renal function
  - for purposes of resuscitation
  - in the event that a mesenteric angiogram is required
- Bleeding time if the patient has been on antiplatelet medication
- Blood typing and crossmatching for PRBC
- Check availability of fresh-frozen plasma and platelets
  - may be required if the patient has been on anticoagulants or platelet aggregation inhibitors

- Lower GI bleed can be
  - Occult
  - Melena
  - Intermittent scant hematochezia
  - Massive lower GI bleed

Whenever you see a LGI bleed, ask yourself, into which of the above 4 broad categories it belongs to and then think of the differential diagnosis and plan on the tests/procedures to be performed

#### OCCULT FECAL BLEED

- Chronic LGIB that presents with occult fecal blood <u>should undergo</u> <u>colonoscopy</u>
- Do upper endoscopy
  - if a source is not identified on colonoscopy
  - if there are upper-GI symptoms
  - if there is anemia

#### MELENA

- Upper endoscopy first, as an upper-tract source is more likely
- Do colonoscopy
  - if an upper-GI source is not identified
  - if there are lower-GI symptoms
  - if screening colonoscopy is indicated

Darker blood denotes a more proximal source of bleeding, but <u>remember</u>: occasionally some cases of massive UGI bleeding can present with bright red blood per rectum. Patient is usually in shock.

#### INTERMITTENT SCANT HEMATOCHEZIA

- Chronic intermittent passage of small amounts of visible red blood is the most common pattern of LGIB
- Usually from an anorectal or a distal colonic source
- Hence, the initial evaluation should be digital rectal examination, anoscopy and sigmoidoscopy
- Patients
  - over 50 years of age
  - with anemia
  - with significant risk factors for colorectal neoplasia
  - with worrisome symptoms, such as weight loss or change in bowel habits
- Young, otherwise healthy patients with a <u>convincing</u>, <u>benign source</u> of bleeding on proctosigmoidoscopy, such as hemorrhoids or anal fissures, generally do not need to undergo colonoscopy for further evaluation

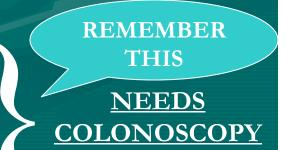

### MASSIVE ACUTE BLEEDING

- Quick clinical evaluation and prompt **RESUSCITATION**
- NG tube placement is done
- A clear NG-tube aspirate <u>DOES NOT</u> rule out an upper GI source
- Presence of bile makes an upper GI source of bleed unlikely
- Upper endoscopy should be performed after colonoscopy where a colonic source is not identified

## Procedures used for localization of LGI bleed

(localization is important in any bleed, but this pertains to massive bleed)

Technique	Advantages	Disadvantages
Radionuclide imaging (Tagged RBC scan)	- Noninvasive & safe - High sensitivity	<ul> <li>Does not localize site of bleeding</li> <li>May need to be done during</li> <li>active bleeding</li> </ul>
Mesenteric Angiography	<ul> <li>Accurate anatomic localization</li> <li>Does not require bowel prep</li> <li>Can use catheter for vasopressin infusion or embolization</li> </ul>	<ul> <li>Variable sensitivity</li> <li>Complications of angiography</li> <li>Has to be <u>performed during active</u></li> <li><u>bleeding</u></li> </ul>
Colonoscopy	<ul> <li>Precise localization</li> <li>Potential therapeutic intervention</li> <li>electrocoagulation</li> <li>inject epinephrine solution</li> <li>thermal heater probe</li> <li>sclerotherapy</li> </ul>	<ul> <li>Variable sensitivity</li> <li>Poor visualization due to</li> <li>too much blood</li> <li>unprepared colon</li> <li>Risks of sedation in acutely bleeding patient</li> </ul>

## MANAGEMENT OF LOWER GI BLEED

#### Colonoscopy

- Colonoscopy is most appropriate as the initial diagnostic procedure
  - in patients presenting with acute hemorrhage that has ceased
  - in patients with a more moderate degree of bleeding
- Perform colonoscopy ASAP in the course of evaluation
  - most episodes of hemorrhage cease spontaneously

#### Tagged RBC scan (99mTc-red blood cell scan)

- Rates of bleeding as low as 0.1-0.5 ml/min can be detected
- Accurately identify a source of bleeding in up to 85%, if actively bleeding at the time of injection and initial imaging



- Always confirm with mesenteric angiography or colonoscopy
- Never plan surgery based solely on tagged RBC scan

#### Mesenteric arteriography

- Selective injection of radiographic contrast into the SMA &/or IMA
- Rate of bleeding at a rate of 0.5-1.0 ml/min or greater
- Accurately identify arterial hemorrhage in 45% to 75%, if actively bleeding at the time of injection of the contrast

## Tagged RBC Scan

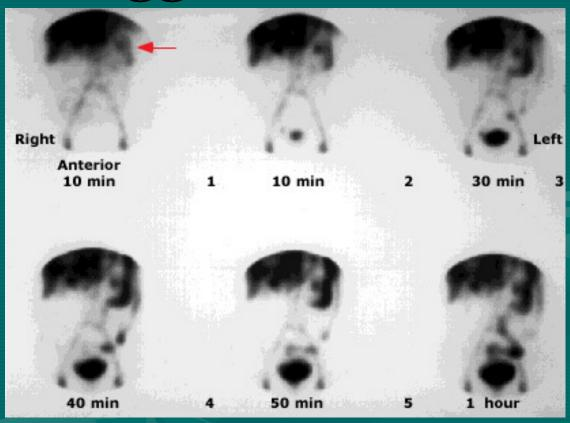

### Bleeding is noted in the LUQ

- As the radiotracer is going inferiorly (towards the rectum) we infer that the bleeding is at the splenic flexure.
- If the path of the radiotracer was from left to right side of the abdomen,
   then the bleeding is probably from the small bowel.

## MANAGEMENT OF LOWER GIBLEED

- Depends on the diagnosis
- <u>Majority have a self-limited illness</u> and an uncomplicated source
- Do not forget the co-morbidities
- Treatment
  - Inpatient vs. Outpatient management
  - Medical management
  - Office (clinic) based management
  - Surgical management

### MANAGEMENT OF LOWER GI BLEED

### Surgery

- Indications
  - ongoing hemorrhage
  - transfusion of >6 units of PRBC, ongoing transfusion requirement
  - persistent hemodynamic instability
  - recurrent lower gastrointestinal hemorrhage
- Always attempt to localize the bleeding site pre-operatively
- Surgical Options in <u>acute</u> LGI bleed
- 5
- Segmental colectomy if bleeding site is known pre-op
- Subtotal colectomy if bleeding site is unknown, but not from the small bowel
- Ileostomy or colostomy if indicated with the above procedures
- Never do blind segmental colectomy, rebleeding rates are 50-75%
- Mortality after colectomy for acute LGIB overall is 5%.

## Diagnostic Hints for LGIB

Symptoms	Possible Diagnosis
Abdominal pain & bleeding	Ischemic bowel disease
	Inflammatory bowel disease
	Ruptured abdominal aortic aneurysm
Painless bleeding	Diverticular disease
	Angiodysplasias
	Hemorrhoids
	Benign & Malignant neoplasms
	Proctitis
Bloody diarrhea	Infectious colitis
	Inflammatory bowel disease
	Ischemic bowel disease
Constipation & bleeding	Colorectal malignancy
	Hemorrhoids
	Diverticular disease
Rectal pain & bleeding	Anal fissures
	Hemorrhoids

#### ALGORITHM - MANAGEMENT OF MASSIVE LGI BLEED

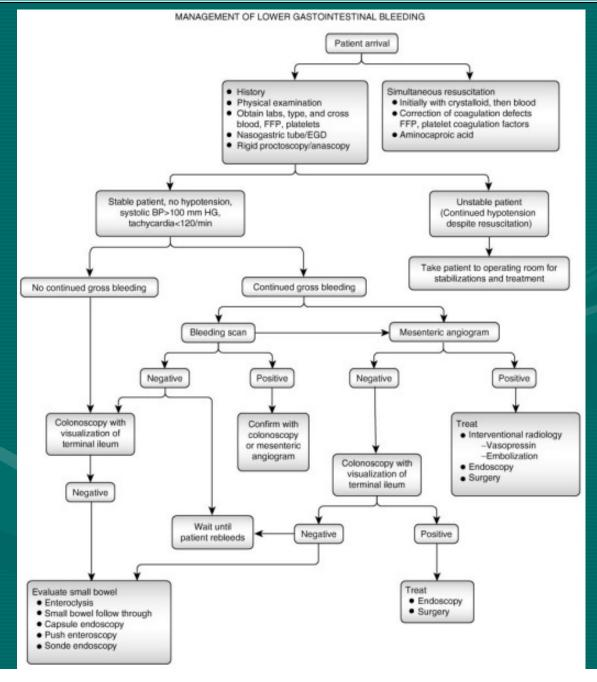

This is too

#### ALGORITHM - MANAGEMENT OF MASSIVE LGI BLEED

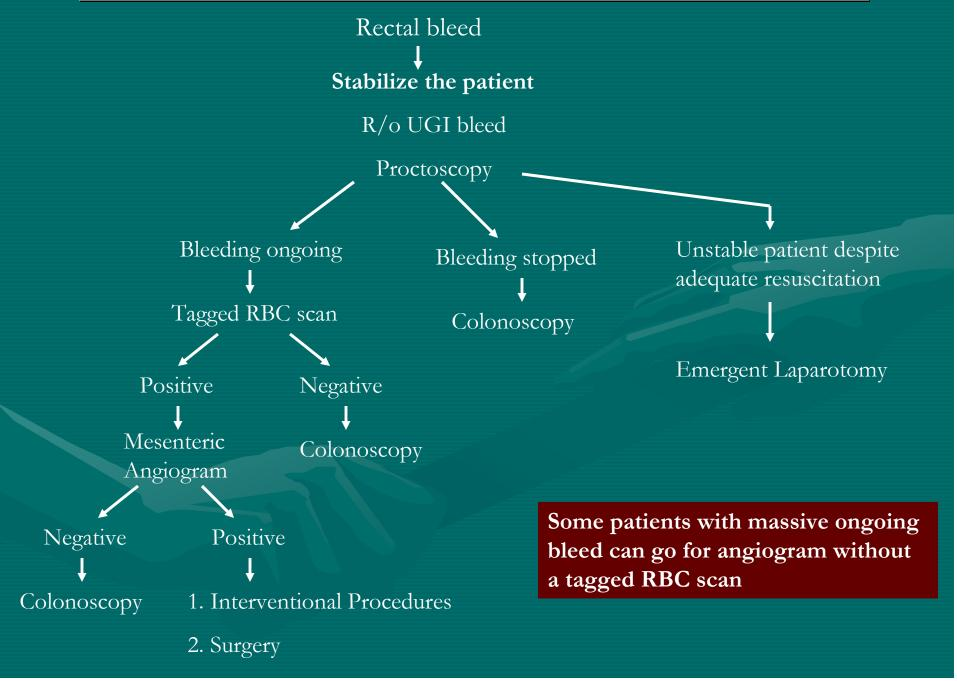

## LOWER GI BLEED - SUMMARY

- LGIB is defined as bleeding from a source distal to the ligament of Treitz.
- An upper endoscopy to look for an UGI source of bleeding should be done if a source is not identified on colonoscopy, especially if there is a history of UGI symptoms or anemia.
- Colonoscopy is recommended in the early evaluation of severe acute LGIB.
- Colonoscopy is effective in the diagnosis and treatment of LGIB.

## LOWER GI BLEED - SUMMARY

- Thermal coagulation and/or epinephrine injection can be used in the treatment of bleeding diverticula, vascular ectasia or postpolypectomy bleeding.
- Angiography and/or tagged-RBC scan can be used in the setting of active, persistent bleeding or if endoscopy is nondiagnostic.
- Preoperative localization of bleeding should be attempted in all patients before surgical intervention
- Aspirin and NSAIDs should be avoided in patients with a history of lower-GI bleeding if possible

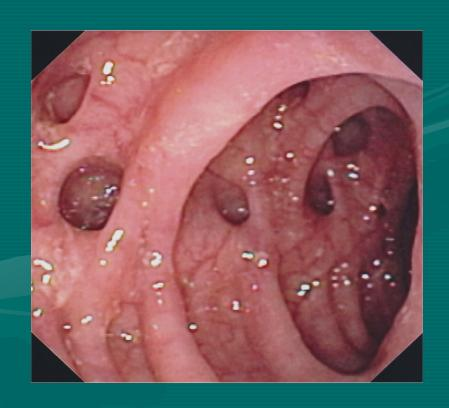

# DIVERTICULAR DISEASE DEFENITIONS

- Diverticulum is a sac-like protrusion of the colonic wall.
- Diverticulosis merely describes the presence of diverticula.
- Diverticulitis refers to inflammation of diverticula.
- Diverticular disease is a term encompassing diverticulosis and diverticulitis.

#### NATURAL HISTORY

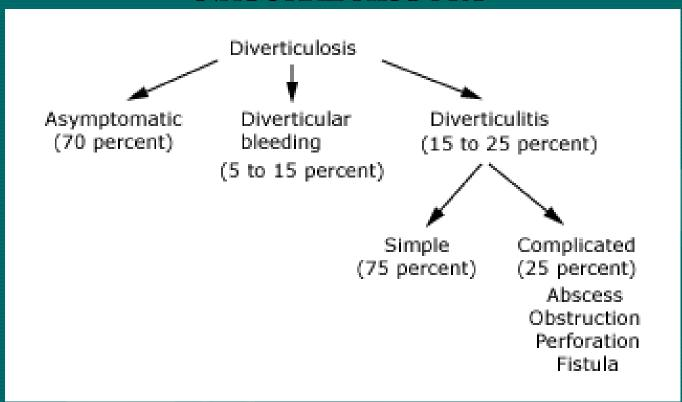



- Symptomatic diverticular disease includes
  - hemorrhage
  - diverticulitis
  - complications of diverticulitis abscess, fistula, obstruction, free perforation

# DIVERTICULAR DISEASE EPIDEMIOLOGY

- Prevalence of diverticular disease is age-dependent
  - 5% at age 40, to 30% by age 60, to 65% by age 85.
- Geographic variations exist both in the prevalence and pattern of diverticulosis.
  - "Westernized" nations
    - have prevalence rates of 5 to 45%
    - is predominantly left-sided (95% of have sigmoid diverticula, while 35% also have more proximal disease)
  - In Africa and Asia
    - prevalence is less than 0.2%
    - is usually right-sided

# DIVERTICULAR DISEASE ETIOLOGY

- Environmental and lifestyle factors play an important role in the pathogenesis
  - low dietary fiber predisposes to the development of diverticular disease
  - dietary fiber, by producing a large bulky stool, results in a wider-bore colon that is less likely to permit segmental muscular contractions and therefore less likely to develop diverticula
  - lack of vigorous exercise may be a risk factor for diverticular disease
  - the risk of developing symptomatic diverticular disease was inversely related to overall physical activity

#### PATHOPHYSIOLOGY OF DIVERTICULA FORMATION

- A typical colonic diverticulum is a <u>"false" or pulsion</u> diverticulum, i.e.
  - it does not contain all layers of the wall as a true (congenital) diverticulum does

 instead, <u>mucosa and submucosa herniate through the muscle layer</u>, <u>covered only by serosa</u>.

- Diverticula develop at the sites where the vasa recta penetrate the circular muscle layer
- Mucosa protrudes through this area of weakness

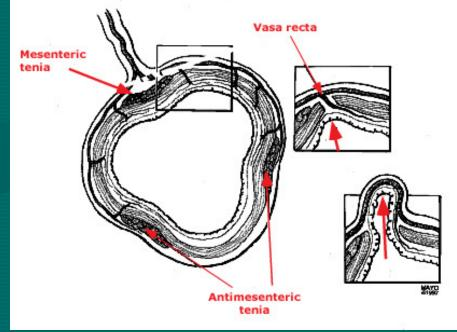

#### PATHOGENESIS OF DIVERTICULAR HEMORRHAGE

- As a diverticulum herniates,
  - the penetrating vessel becomes stretched over the dome of the diverticulum
  - separated from the bowel lumen only by mucosa
- Over time, this vasa recta is exposed to injury along its luminal aspect
  - eccentric intimal thickening and thinning of the media occurs
  - segmental weakness of the artery results
  - predisposing to rupture into the lumen

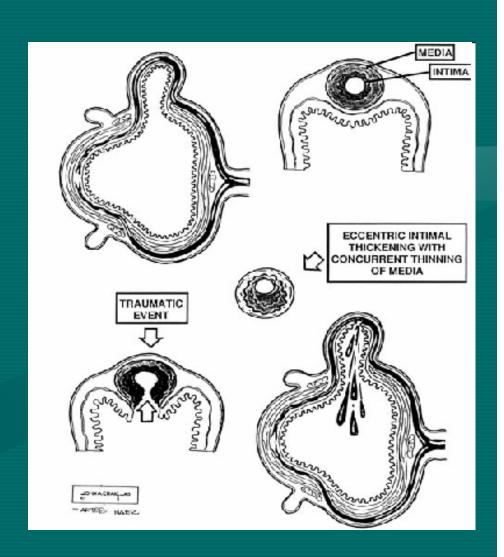

## **DIVERTICULAR DISEASE**PATHOGENESIS OF DIVERTICULAR HEMORRHAGE

- Diverticular bleeding typically occurs in the absence of diverticulitis
- Right-sided diverticula
  - have wider necks and domes
  - expose the vasa recta to injury over a greater length
  - higher incidence of right-sided hemorrhage

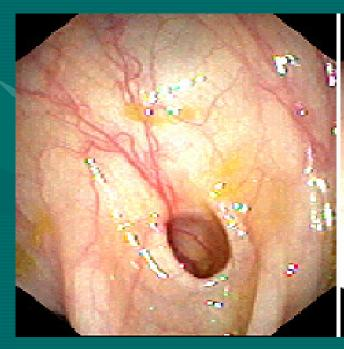

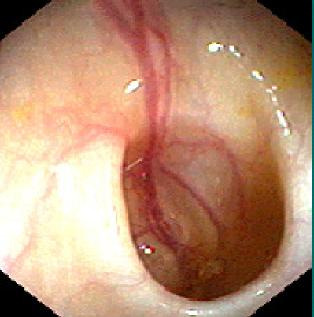

Endoscopy showing a blood vessel within a diverticulum. The blood vessel is separated from the bowel lumen only by mucosa.

## DIVERTICULAR DISEASE PATHOPHYSIOLOGY OF DIVERTICULITIS

- Diverticulitis, ie, inflammation of diverticula
  - produces variable clinical manifestations, ranging from subclinical inflammation to generalized peritonitis.
- The <u>underlying cause is micro- or macroscopic perforation</u> of a diverticulum.
- Pathophysilogy: one of two mechanisms
  - obstruction of diverticula (eg: by fecoliths), increases diverticular pressure and leads to perforation
  - erosion of the diverticular wall by increased intraluminal pressure or inspissated food particles leads to inflammation and focal necrosis, resulting in perforation.

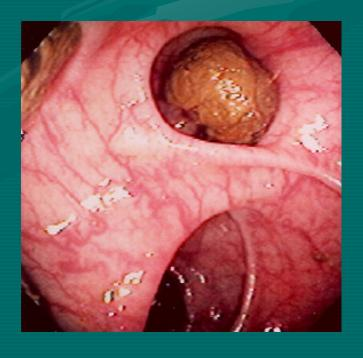

## **DIVERTICULAR DISEASE**PATHOPHYSIOLOGY OF DIVERTICULITIS

- The inflammation is frequently mild, and a small perforation is walled off by pericolic fat and mesentery
- If inflammatory process is localized, it results in
  - phlegmon
  - localized abscess
  - fistula
  - obstruction
- Poor containment of this inflammatory process results in free perforation and generalized peritonitis

#### **ASYMPTOMATIC DIVERTICULOSIS:**

- Most are asymptomatic (70%)
- Diagnosed by colonoscopy or CT or Barium studies
- May also see marked thickening of the colon wall
- Treatment is high-fiber diet (35 g/day)
- Routine screening of colon should always be employed

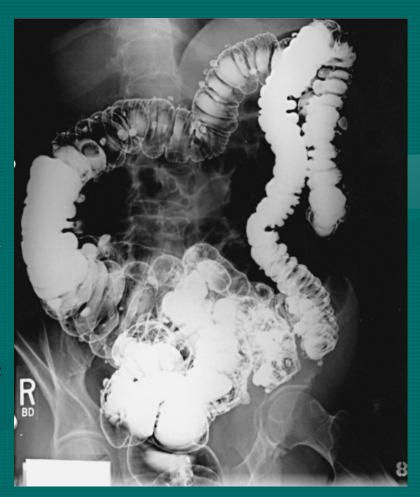

<u>Pancolonic diverticulosis</u>: There is marked redundancy and overlapping of the sigmoid colon, which obscures the definition of intraluminal lesion.

## DIVERTICULAR DISEASE DIVERTICULITIS

- Diverticulitis are of two types:
  - uncomplicated
  - complicated
- Of the patients with diverticulosis, 10-25% will develop an episode of acute diverticulitis in their lifetime
- Longer the duration of diverticulosis, higher the chance of an attack of diverticulitis



60-80% of patients treated for an episode of acute diverticulitis will respond to medical therapy

#### DIVERTICULITIS – Natural History

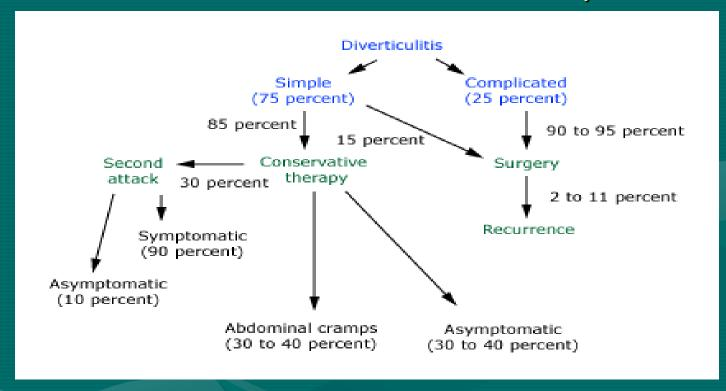

- With recurrent episode of diverticulitis response is lower
- Risk of complications increases with recurrent disease
- Complete recovery decreases with recurrent disease
- Natural history is same for younger (<50) patients as an older patient, hence management is same

## DIVERTICULAR DISEASE DIVERTICULITIS - Clinical Diagnosis

- Uncomplicated diverticulitis refers to the
  - local inflammation of the colon
  - no evidence of pericolonic abscess, fistula, obstruction or free perforation
- "classical triad" of presentation
  - left lower quadrant pain
  - fever
  - leukocytosis

- Diverticulitis is most common in the sigmoid colon
- Minor symptoms nausea, diarrhea, frequency of urination, constipation
- Sigmoid diverticulitis can present with RLQ pain as sigmoid colon is redundant, especially in the elderly.
- Classic clinical symptoms are enough to establish the diagnosis and to begin antibiotic therapy.



# DIVERTICULAR DISEASE DIVERTICULITIS

- Differential diagnosis consists largely of
  - inflammatory bowel disease
  - ischemic colitis
  - tumors (sometimes closely mimics diverticulitis)
  - urologic disorders
  - gynecologic disorders
  - irritable bowel syndrome (can be difficult to differentiate from mild diverticulitis, but IBS do not have fever and leukocytosis)

HENCE ALWAYS RULE OUT MALIGNANCY

## **DIVERTICULIAR DISEASE DIVERTICULITIS - Evaluation**

- **DONOT** do barium enema in acute diverticulitis
  - can perforate and cause barium peritonitis
- **DONOT** do endoscopy in acute diverticulitis
  - can perforate, spread infection
- Plain X-ray of abdomen :- see bowel loops, r/o free air
- CT scan is the test of choice
  - more sensitive for the diagnosis of diverticulitis
  - evaluates for complications of diverticulitis
  - useful for CT guided procedures
  - useful for follow up, if patient worsens
  - evaluates for other pathology

#### **DIVERTICULITIS** - acute phase

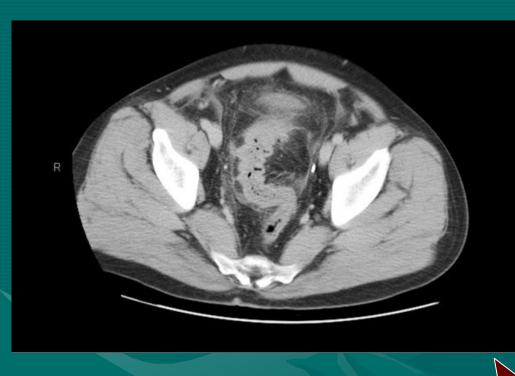

CT scan of abdomen and pelvis with IV & PO contrast

- inflammatory thickening of the involved colon
- pericolonic fat stranding due to edema
- diverticulosis of the adjacent colon
- evaluate for abscess, fistula, perforation, obstruction

CT scan of a patient with acute diverticulitis

- colon wall thickening
- surrounding inflammation (fat stranding)

This is the typical uncomplicated diverticulitis

#### COMPLICATED DIVERTICULITIS

#### IMPORTANT SLIDE

- Complicated diverticulitis describes the development of
  - perforation, obstruction, abscess, or fistula
  - arise in about 25% during or after their first presentation.
- <u>Patients with complicated disease will require an operation</u>, either acutely or on an elective basis.
- Emergent or urgent indications for surgery during the acute phase
  - free perforation with generalized peritonitis
  - abscess not amenable to percutaneous drainage
  - obstruction
  - clinical deterioration or failure to improve with conservative management

## DIVERTICULAR DISEASE COMPLICATED DIVERTICULITIS

#### Diverticulitis with abscess

- Unresolving pain localized to LLQ
- Tender abdominal mass (not always)
- Tender rectal exam with pelvic abscess (not always)
- Persistently elevated WBC count

#### Diverticulitis with generalized peritonitis

- Patient is sicker (altered mental status, shock, etc...)
- Severe abdominal pain
- Abdominal tenderness with guarding
- Abdominal distention
- High WBC count
- CxR or AxR may show free air

#### DIVERTICULITIS – Pericolic abscess

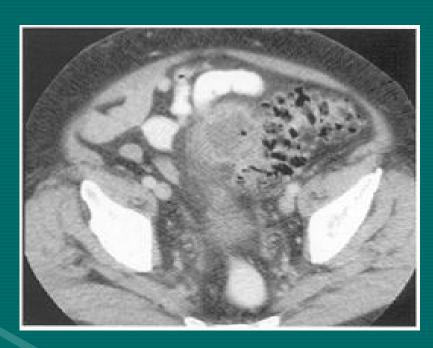

#### CT of pericolic abscess

Typical changes are present with

- gas outlining the diverticula.
- there is a large pericolic abscess with one small pocket of gas
- the adjacent fat shows inflammatory changes

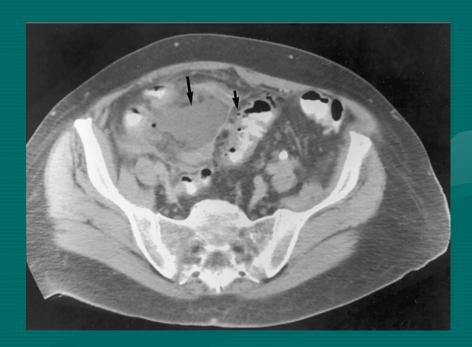

## CT scan of peridiverticular abscess showing

- a small interloop fluid collection (long arrow)
- an adjacent thickened sigmoid colon with small diverticula (short arrow)

#### COMPLICATED DIVERTICULITIS

#### Diverticulitis with fistula

- formed when abscess drains into an organ
- colo-vesical fistula is the commonest (65% of fistulas due to diverticulitis)
- fistula to vagina, small intestine, skin are possible
- presence of fistula due to diverticulitis is not a surgical emergency
- fistula formation may improve patient's condition as the abscess is drained
- percutaneous drain placement can result in colo-cutaneous fistula

#### Colo-vesical fistula leads to

- recurrent UTI
- pnuematuria
- fecaluria
- CT scan shows air in the bladder

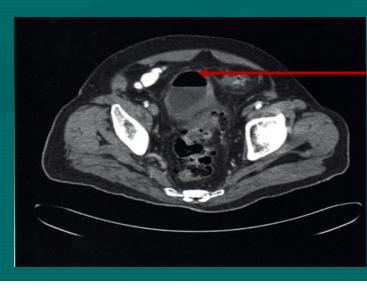

Air in the bladder

#### **DIVERTICULITIS - Treatment**



## <u>Uncomplicated diverticulitis</u> $\rightarrow$ <u>conservative medical therapy</u>

- Depending on severity
  - Mild disease outpatient management with oral antibiotics
  - Moderate disease inpatient management with IV antibiotics, bowel rest, IVF



Antibiotics should cover gram-negative rods and anaerobes, as these are the most frequent bacteria involved.

- ciprofloxacin and metronidazole are antibiotics frequently chosen

#### OR

- any broad-spectrum antibiotic covering anaerobes (eg: pipercillin/tazobactum)
- If not responding admit and reCT scan to r/o a complication
- Encourage high fiber diet

#### 3 - STAGE OPERATIVE APPROACH TO DIVERTICULITIS

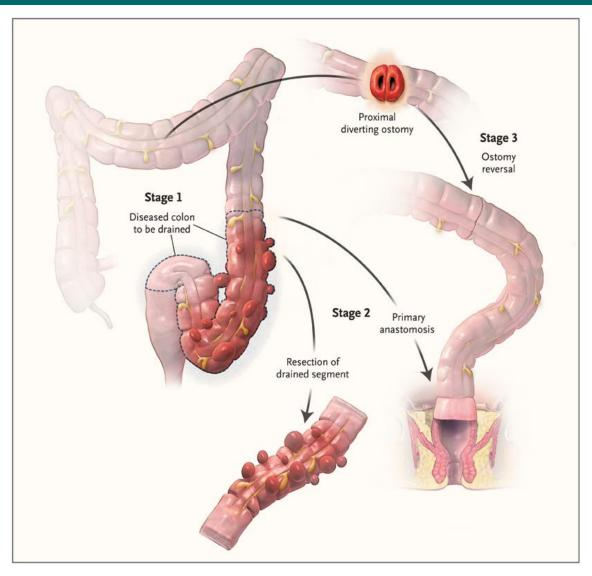

- 1<sup>st</sup> operation the diseased colonic segment is drained, and a diverting ostomy (usually a transverse colostomy) is created proximally. This first stage allows for fecal diversion and drainage of infection.
- 2<sup>nd</sup> operation the diseased colon is resected, and a primary colorectal anastomosis is performed.
- 3<sup>rd</sup> operation the ostomy is reversed to reestablish bowel continuity.
- The three-stage procedure is rarely performed and is considered only in critical situations in which resection cannot be performed safely

#### 2 - STAGE OPERATIVE APPROACH TO DIVERTICULITIS

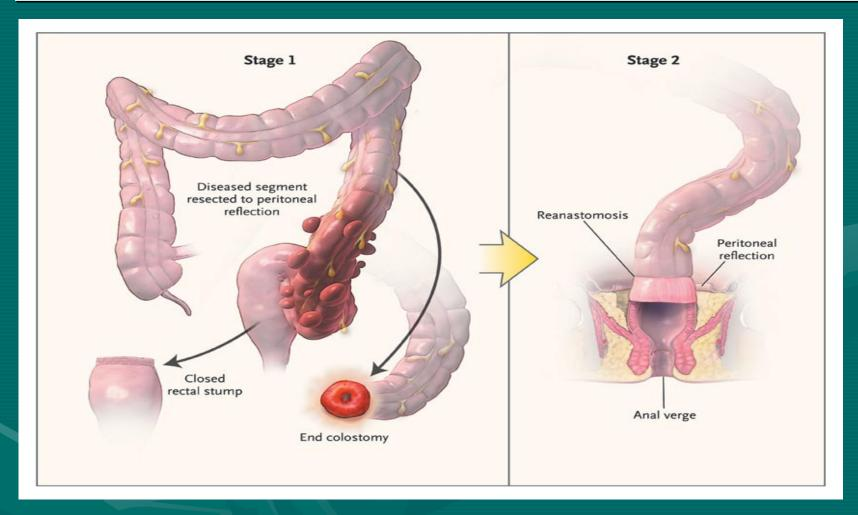

- 1st operation the diseased segment of bowel is resected, an end colostomy is performed, and the distal rectal stump is oversewn (Hartmann's procedure).
- 2<sup>nd</sup> operation colonic continuity is reestablished. The margin of resection should include the entire sigmoid colon to reduce the risk of recurrence

#### COMPLICATED DIVERTICULITIS



### Treatment of diverticular abscess

- Percutaneous drainage (CT or US guided)
- If not feasible (or not adequately drainable)
  - do urgent laparotomy & Hartmann's operation (sigmoid resection with end colostomy)
  - do colonoscopy after 6-8 weeks
  - do take-down of colostomy and a colorectal anastomosis after 12 weeks
- If successful,
  - remove drain after abscess is drained
  - do colonoscopy 6 weeks later
  - do sigmoid resection with primary anastomosis

#### COMPLICATED DIVERTICULITIS



### Treatment of generalized peritonitis

- do urgent laparotomy & Hartmann's operation (sigmoid resection with end colostomy)
- do colonoscopy after 6-8 weeks
- do take-down of colostomy and a colorectal anastomosis after 12 weeks
- Treatment of diverticulitis with fistula
  - Excision of the diseased segment of the colon and closure of the hole in the bladder/other organ
  - Do colonoscopy prior to surgery to r/o malignancy

# **DIVERTICULAR DISEASE**COMPLICATED DIVERTICULITIS

Stricture due to diverticulitis can cause large bowel obstruction

- Always rule out malignancy
- Resection of the offending segment is needed
- Small bowel obstruction is a possibility
  - SB may get adherent to the inflamed colon
  - Lysis of adhesions & resection of the offending segment of colon may be needed

### **DIVERTICULITIS**

#### Some Key Points

- LLQ pain, fever suspect acute diverticulitis, get CT scan of abdomen/pelvis
- On CT scan answer these 2 questions
  - Is it diverticulitis?
  - If so, is it complicated or uncomplicated?
- Patients with complicated disease will require an operation, either acutely or on an elective basis.
- Emergent or urgent indications for surgery during the acute phase
  - free perforation with generalized peritonitis
  - abscess not amenable to percutaneous drainage
  - obstruction
  - clinical deterioration or failure to improve with conservative management
- Elective surgery for diverticulitis
  - Complicated diverticulitis managed conservatively during the acute phase
  - Recurrent diverticulitis (after 2-3 attacks)
  - Patients who have a fistula or stricture/obstruction due to diverticulitis
  - Inability to rule out malignancy
  - Immunosuppressed patients even after one attack of diverticulitis

## **DIVERTICULAR DISEASE**

#### Management algorithm for diverticulitis

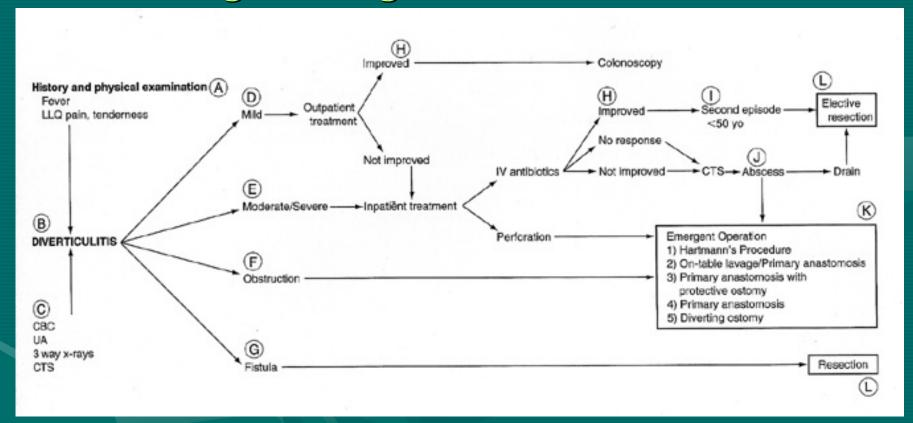

#### Addendum to the algorithm

- Most physicians would get a CT scan at the time of presentation
- The emergency operation done is the Hartmann's procedure. The other choices are done only in selected patients.

# COLON AND RECTAL CANCER

#### Cancer Statistics - 2008

	Estimated New Cases*	HAMI	15	PS				
and ample	AN THE LOUIS			Males	Females	S		
HILL CHILLY	Prostate	186,320	25%			Breast	182,460	26%
Contraction of the Contraction o	Lung & bronchus	114,690	15%			Lung & bronchus	100,330	14%
	Colon & rectum	77,250	10%		X	Colon & rectum	71,560	10%
	Urinary bladder	51,230	7%			Uterine corpus	40,100	6%
	Non-Hodgkin lymphoma	35,450	5%			Non-Hodgkin lymphoma	30,670	4%
	Melanoma of the skin	34,950	5%			Thyroid	28,410	4%
	Kidney & renal pelvis	33,130	4%			Melanoma of the skin	27,530	4%
	Oral cavity & pharynx	25,310	3%			Ovary	21,650	3%
	Leukemia	25,180	3%			Kidney & renal pelvis	21,260	3%
	Panc	18,770	3%			Leukemia	19,090	3%
a banadi	MALITURE TO THE PARTY OF THE PA	745,180	100%			All Sites	692,000	100%
SAU VIIIIIA	The state of the s							
11/1/2/2/2/2/2/2/2/2/2/2/2/2/2/2/2/2/2/	Samated Deaths							
				Males	Females	S		
	Lung & bronchus	90,810	31%			Lung & bronchus	71,030	26%
	Prostate	28,660	10%			Breast	40,480	15%
	Colon & rectum	24,260	8%		X	Colon & rectum	25,700	9%
	Pancreas	17,500	6%			Pancreas	16,790	6%
	Liver & intrahepatic bile duct	12,570	4%			Ovary	15,520	6%
	Leukemia	12,460	4%				9,370	3%
	Leukemia Esopha <b>u</b> us	12,460	4%		HOIL	FINALLY GULLE	9,370 9,250	3% 3%
a. Ib. watti		12,460	4% 1113		NUIL	Uterine corpus	53	
Ond omoti		12,460	4% 1111 3%	18		Uterine corpus Liver & intrahepatic bile duct	9,250	3%
2ml amoli!		12,460 10 8,100	Me			8.50	9,250 7,470	3% 3%

# COLORECTAL CANCER

- Is a common cancer
- Countries of the Western world have a higher incidence
- Lifetime probability for colorectal cancer
  - men: 1 in 17
  - women: 1 in 19
- African Americans
  - higher incidence than Caucasians
    - ratio of 1.2 (men)
    - ratio of 1.3 (women)
  - higher mortality than Caucasians ratio of 1.4 for both sex
- Incidence and mortality rate of CRC is decreasing

# COLORECTAL CANCER

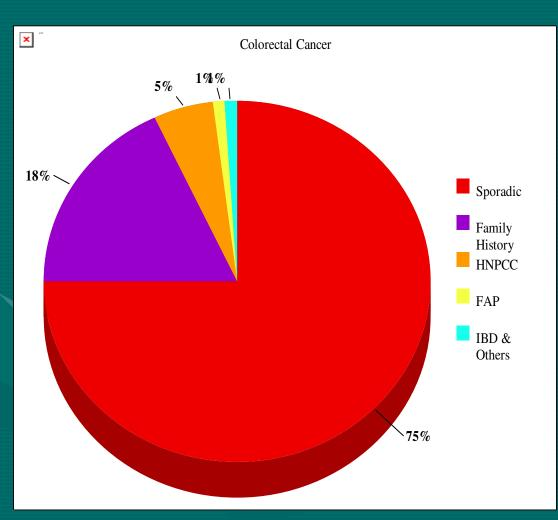

Sporadic: 70-80%

Family h/o CRC : 15-20%

HNPCC: 4-7%

FAP: 1%

IBD & others: 1%

## **COLORECTAL TUMORIGENESIS**

- Molecular and genetic pathways are involved in the genesis of colorectal cancer
- Tumor suppressor genes, DNA mismatch repair genes, and proto-oncogene all contribute to colorectal neoplasia, both in the sporadic and inherited forms
- Adenoma-carcinoma sequence, i.e. adenomatous polyp progresses to cancer



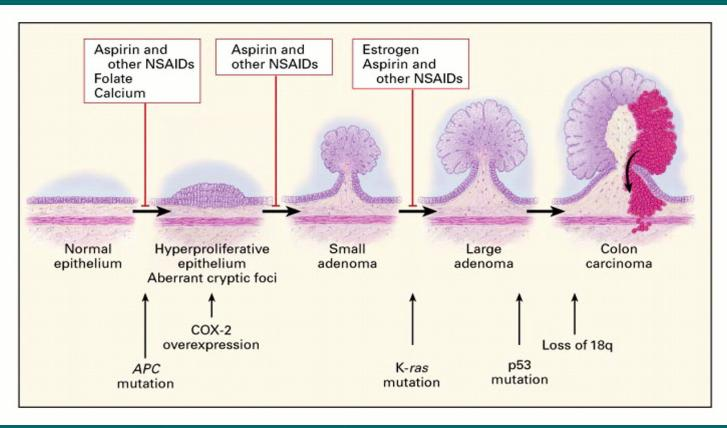

Colon Carcinogenesis and the effects of chemopreventive agents

#### **COLORECTAL POLYPS**

- Colorectal polyps can be
  - sporadic or hereditary
  - neoplastic or non-neoplastic
- Hyperplastic polyp is the most common of all colorectal polyps
- Tubular adenoma: 65-80%
  - most common neoplastic polyp
  - are most often pedunculated
  - generally less atypia in tubular adenomas
- Tubulovillous: 10-25%
- Villous adenomas : 5-10%
  - are more commonly sessile
  - severe atypia or dysplasia (precancerous cellular change) is found more often in villous adenomas
- Bigger the polyp, higher the incidence of invasive carcinoma
- More the villous component, higher the incidence of carcinoma

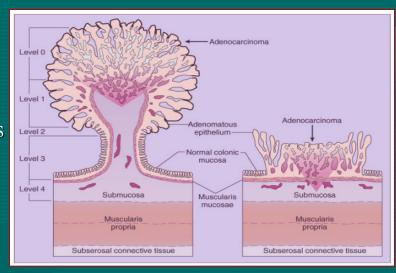

# COLORECTAL CANCER RISK FACTORS

- Age
  - incidence increase significantly between the ages of 40 and 50
  - 90% of cases occur after age 50
- Inflammatory bowel disease UC > CD
- Personal history of colorectal cancers or adenomatous polyps
  - metachronous CRC incidence is 0.33% per year
- Hereditary Colon Cancer Syndromes
  - Familial adenomatous polyposis (FAP) syndrome
  - Hereditary nonpolyposis colon cancer (HNPCC)
  - Family history of sporadic cancers or adenomatous polyps

# COLORECTAL CANCER RISK FACTORS

## Probably related

- Long-term consumption of red meat or processed meats
- High-fat and low-fiber consumption
- Cigarette smoking
- Prior pelvic irradiation
- Obesity

#### Probably protective

- Intake of a diet high in fruits and vegetables
- Regular physical activity
- Postmenopausal hormone use
- Anti-oxidants, vitamins,Calcium, Magnesium
- Medications :NSAID/aspirin, statins

# COLORECTAL CANCER

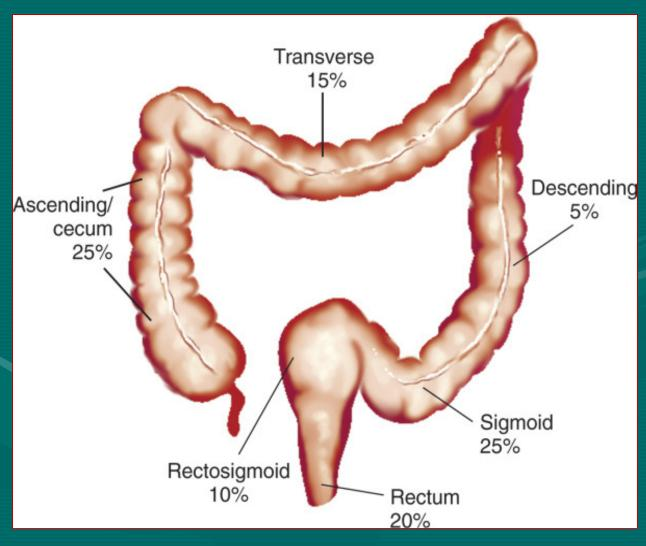

#### NOTE:

Only about one half of cancers are within the reach of the flexible sigmoidoscope. Hence full colonoscopy is important.

Distribution of colorectal cancers within the colon

#### HEREDITARY COLON CANCER SYNDROMES

- Family history of sporadic cancers
  - RR of 2.25 if 1st degree relative has CRC
  - Higher incidence if relative had CRC at a younger age
  - Higher incidence if more relatives are involved
- Hereditary nonpolyposis colon cancer (HNPCC)
  - autosomal dominant
  - two subgroups Lynch syndrome I & Lynch syndrome II
  - 70%-80% lifetime risk of colorectal cancer
  - nearly 70% of cancers arise in the right colon
  - Lynch II has colonic & extracolonic cancers
- Familial adenomatous polyposis (FAP) syndrome

#### FAMILIAL ADENOMATOUS POLYPOSIS

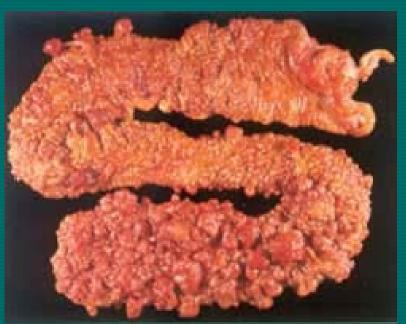

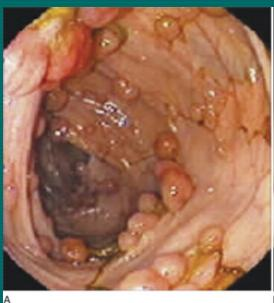

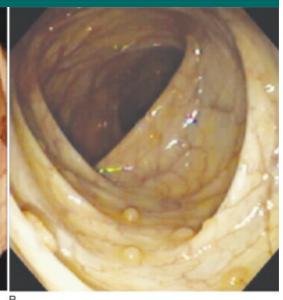

- autosomal dominant
- numerous colonic adenomas typically appear during childhood
- symptoms appear at an average age of approximately 16 years
- colon cancer develop in 100% of untreated individuals by age 45
- variants are Gardner's syndrome, Turcot's syndrome, and attenuated adenomatous polyposis coli

# COLON & RECTAL CANCER SPREAD

#### Lymphatic



- most common mechanism for metastatic disease
- pericolic nodes, then to the nodes at the root of the main vessel
- Hematogenous
  - Liver (most common), lung, brain, bone, etc...
- Transperitoneal/Implantation
  - tumors with serosal involvement shed viable tumor cells
  - spreads within the peritoneal cavity and implant on other organs
  - examples are ovaries, omentum, peritoneal surface, nodules in the rectovesical pouch or pouch of Douglous
  - widespread peritoneal involvement is called carcinomatosis
- Direct extension
  - to any nearby structures by direct infiltration
  - this is T4 disease

- Abdominal pain
  - initially vague, dull, poorly localized
  - partial obstruction
  - peritoneal dissemination
  - intestinal perforation leading to generalized peritonitis
  - locally advanced
- Change in bowel habits
  - narrowed bowel lumen leads to thin caliber of stool, constipation and/or diarrhea
- Bleeding (hematochezia or melena)
  - Proximal cancers melena
  - Distal cancers hematochezia
- Asymptomatic

This is a very worrisome symptom

• Weakness - 20 percent



Anemia without other gastrointestinal symptoms - 11%

- Usually right sided cancers
- May be stool guiac positive
- Weight loss 6 percent
- Intestinal Obstruction
- Unusual presentation
  - fistulas (internal/external)
  - abscess
  - fever & pain (mimics diverticulitis)
- Metastatic disease liver metastasis, ascites, peritoneal nodules, Sister Joseph's nodule, etc...

Any patient over 50 with anemia (man or woman) – RULE OUT colorectal cancer

- May have <u>synchronous cancers</u>
  - two or more distinct primary tumors separated by normal bowel and not due to direct extension or metastasis
  - occur in 3-5% of patients with colon/rectal cancer

HENCE DO A COMPLETE COLONOSCOPY BEFORE STARTING TREATMENT, unless obstructing or nearly obstructing

**ALWAYS** 

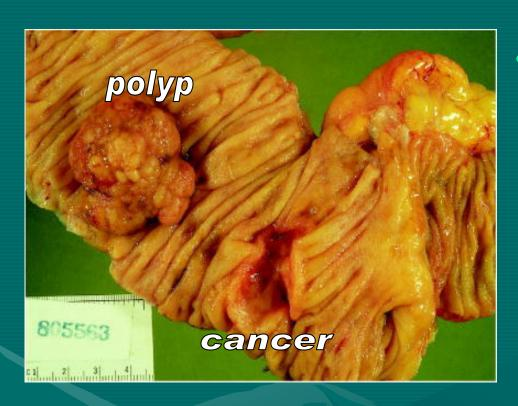

Resected right colon with large benign sessile polyp adjacent to an ulcerated carcinoma

Note: This is unlikely to obstruct

#### Right-sided cancers

- tend to be polypoid or fungating or ulcerating
- unlikely to obstruct
- tends to <u>present with</u><u>weakness</u> & <u>anemia</u>
- may have melena or guiac positive stool
- advanced lesions can cause change in bowel habits and bowel obstruction

Know the differences between RIGHT & LEFT colon cancers

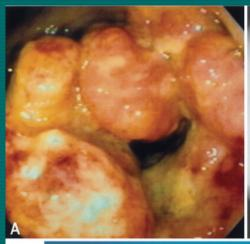

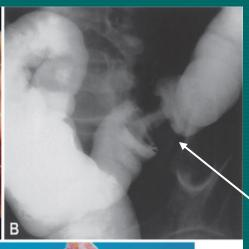

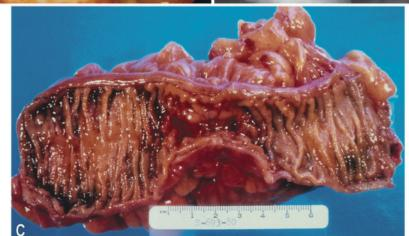



#### Left-sided cancers

- tend to be annular or constricting lesions
- <u>likely to obstruct</u>
- produce an "<u>apple-core</u>" or "<u>napkin-ring</u>" appearance on Ba enema
- tends to present with change in bowel habits & gross bleeding

Colonoscpic view, Ba enema, Resected specimen

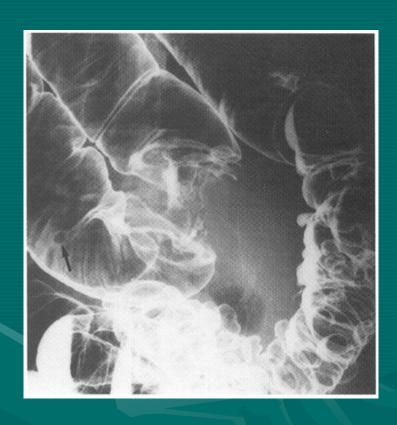

Annular carcinoma in the midtransverse colon with a small, sessile polyp proximally (arrow) and diverticular disease in the descending colon

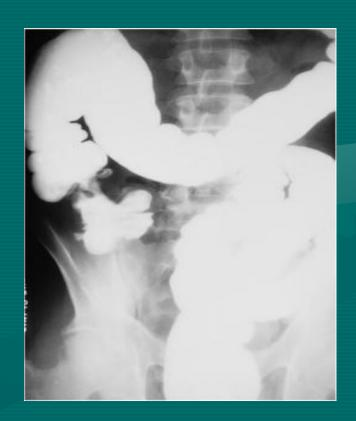

Carcinoma of right colon can also give rise to apple-core lesion

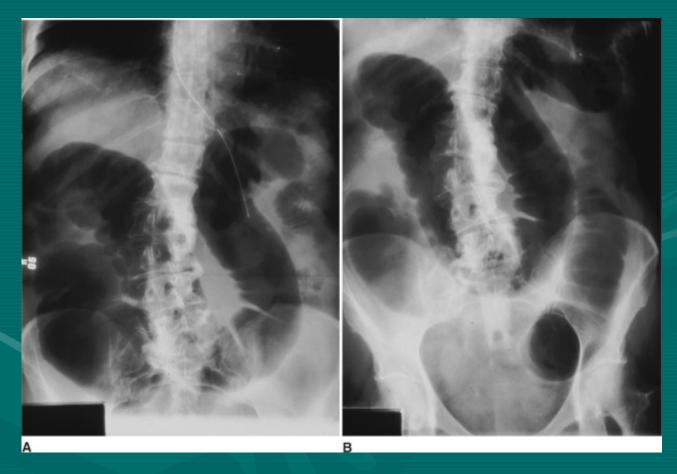

Dilated colon upto the sigmoid colon with no air in the rectum indicates an obstruction

Large bowel obstruction at sigmoid colon caused by carcinoma. **A,** Erect. **B,** Supine.

# CLINICAL MANIFESTATIONS OF RECTAL CANCER

- Most common symptom of rectal cancer is hematochezia
- Unfortunately, this is often attributed to hemorrhoids (by patient & physician), hence correct diagnosis is consequently delayed until the cancer has reached an advanced stage.
- Other symptoms include
  - mucus discharge
  - tenesmus
  - change in bowel habit
  - pain (usually with locally advanced rectal cancer)

Colorectal cancer can co-exist with hemorrhoids.

Hence, always look for a proximal source of bleed

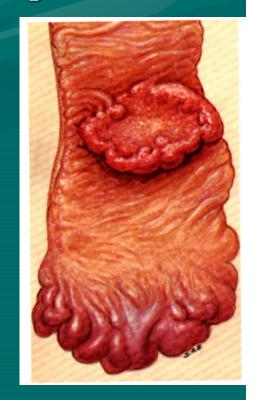

## DIAGNOSIS OF COLORECTAL CANCER

- Colonoscopy
  - single best diagnostic test in symptomatic individuals
  - can localize lesions throughout the large bowel
  - biopsy mass lesions
  - detect synchronous neoplasms
  - remove polyps

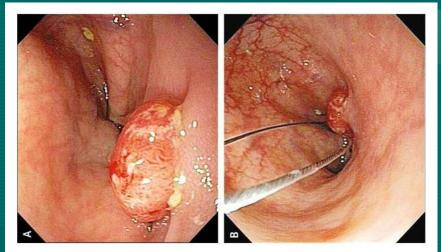

- Double contrast barium enema
  - cannot biopsy the lesion
  - done if unable to reach the tumor with colonoscope for technical reasons

- Assess the local and distant extent of disease
- Thorough History & Physical examination
- Lab tests LFT, CEA
- CT scan of abdomen & pelvis
  - regional tumor extension
  - regional lymphatic disease
  - distant metastases
  - tumor-related complications (e.g., obstruction, perforation, fistula formation)
- Chest X-ray (or CT chest) to rule out lung metastasis
- Endorectal ultrasound for rectal tumors
- PET scans
  - do not add significant information to CT for preoperative staging of CRC

#### PREOP ASSESSMENT OF RECTAL CANCER

Similar to colon cancer patients, but with two significant differences:

- (1) <u>distance from the anal sphincters</u>:
  - needs precise location of the cancer with respect to the anal sphincters
- (2) **extent of local disease**: as determined by
  - depth of penetration into the bowel wall and spread to adjacent LN

#### Location of the tumor is

- best determined with a rigid proctosigmoidoscope
- accurately measure the exact distance from the tumor to the anal sphincter

#### Depth of penetration can be evaluated by

- Digital rectal examination
  - superficially invasive tumors are mobile and deeper ones are tethered
- Endorectal ultrasound (EUS) or MRI (with endorectal coil)

#### Local lymph node involvement is determined by

– Endorectal ultrasound (EUS) or MRI with endorectal coil

# PREOP ASSESSMENT OF RECTAL CANCER ENDORECTAL ULTRASOUND

#### Endorectal ultrasound of T3N1 rectal cancer

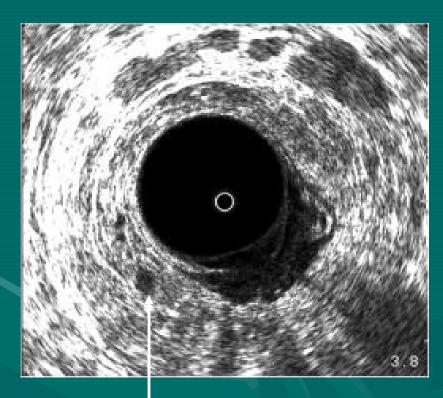

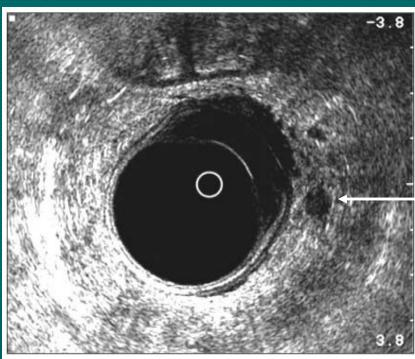

The cancer penetrates through all layers of the rectal wall, and an enlarged lymph node (arrow) is visible

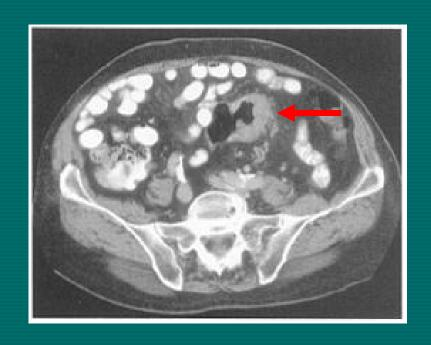

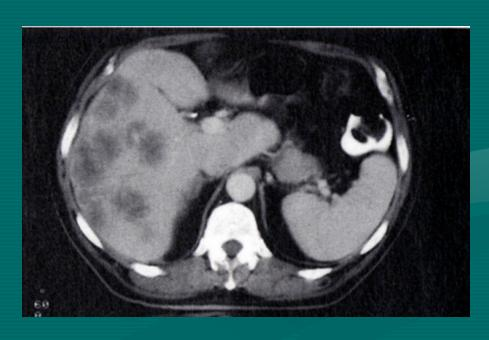

CT scan of a sigmoid cancer

- an irregular narrowed lumen
- spiculated outer border
- sharp demarcation from normal bowel

CT scan of abdomen showing multiple liver metastasis

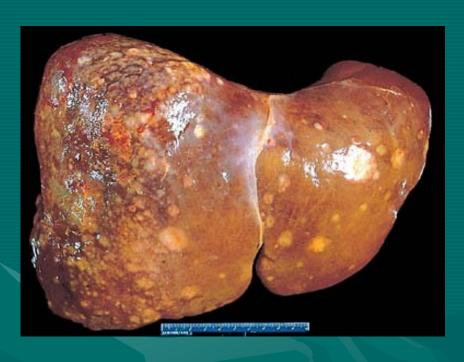

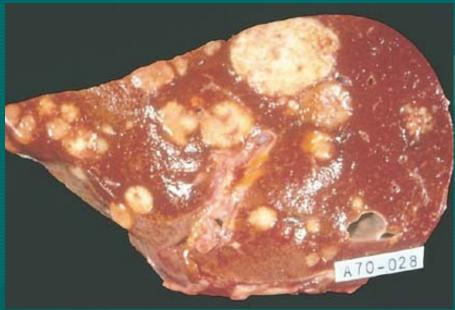

Multiple hepatic metastases from a primary colon adenocarcinoma

#### TNM Staging

Primary Tumor (T)

T1: invades submucosa

T2: invades muscularis propria

T3: invades subserosa or perirectal tissue

T4: invades other organs

Regional lymph nodes (N)

N1: metastasis to 1-3 nodes

N2: metastasis to > 3 nodes

Distant metastasis (M)

M0: no distant metastasis

M1: Distant metastasis

Tis: carcinoma in situ

#### **Dukes Staging**

A: confined to bowel wall

**B**: penetrates bowel wall into serosa or perirectal fat

C: lymph node metastasis

**D**: Distant metastasis

Stage	Dukes Stage	Т	N	M	Survival rate
0	-	Tis	No	$M_0$	100%
I	A	T1/T2	No	$M_0$	90%
II A/B	В	T3/T4	N <sub>0</sub>	$M_0$	80%
III	С	Any T	N1/N2	Mo	60%
IV	D	Any T	Any N	M1	5-25%

### TREATMENT OF CRC

Treatment modalities available

Radical surgery

- Chemotherapy

- Radiotherapy

- Immunotherapy

You have to
REMEMBER
this

Colon cancer

- Stage I, II : Surgery

- Stage IIB\*, III : Surgery followed by chemotherapy

Stage IV : Any modality as indicated

Rectal Cancer

Stage I : Surgery

Stage II, III : Pre-op chemoradiation followed by surgery

Stage IV : Any modality as indicated

\* Stage IIB colon cancer with poor prognostic factors need post-op chemotherapy
Radiation has no role in curative colon cancer, but has a role in curative rectal cancer
If pre-op Stage I rectal cancer is diagnosed to be Stage II post-op, then give post-op
chemoradiation

Poor prognostic factors – lymphovacular invasion, perineural invasion, poorly differentiated

# TREATMENT OF CRC

- The objective of surgery for colorectal adenocarcinoma is
  - removal of the primary cancer with adequate margins
  - regional lymphadenectomy
  - restoration of the continuity of the gastrointestinal tract by anastomosis, if indicated
- The extent of resection is determined by
  - the location of the cancer
  - its blood supply and draining lymphatic system
  - presence or absence of direct extension into adjacent organs.

#### **SURGERY FOR COLON CANCER**

- Ca of cecum/ascending colon:
  - Right hemicolectomy
- Ca of hepatic flexure/proximal transverse colon:
  - Extended right hemicolectomy
- Ca of distal transverse colon:
  - Extended right hemicolectomy including splenic flexure <u>OR</u> left hemicolectomy
- Ca of left colon:
  - Left hemicolectomy
- Ca of sigmoid colon:
  - Sigmoidectomy <u>OR</u> left hemicolectomy

**REMEMBER**: The extent of resection is determined by the location of the cancer, its blood supply, draining lymphatic system & involvement of adjacent structures



# THE ENTIRE LYMPHATIC BASIN OF THE TUMOR HAS TO BE RESECTED

## TREATMENT OF CRC

Right hemicolectomy

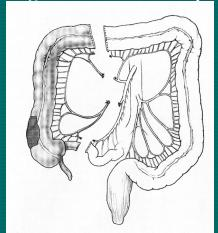

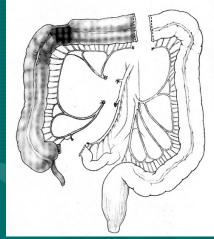

Total colectomy

Left hemicolectomy

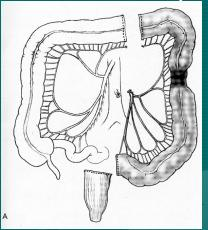

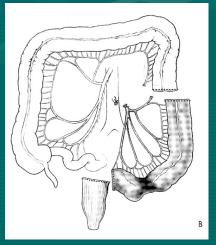

Colectomy for sigmoid Ca

Extended right hemicolectomy

**NOTE**: If colon has synchronous cancers, a total colectomy is required.

Needs lifelong surveillance for the rectum.

# TREATMENT OF CRC

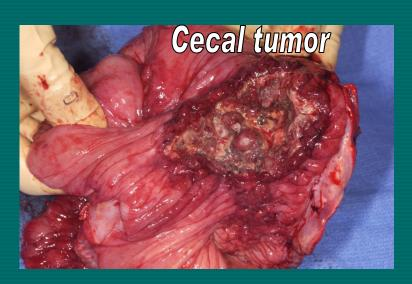

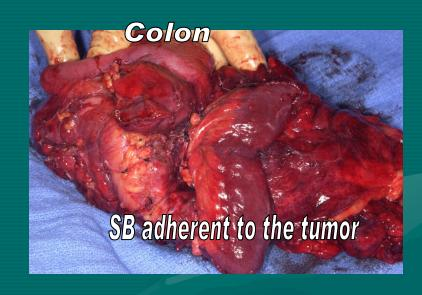

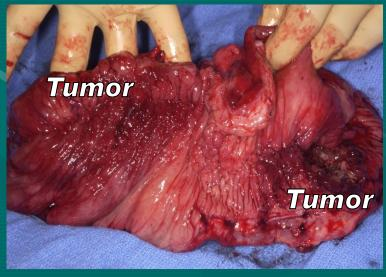

If tumor is infiltrating into nearby structures, that structure has to be removed en bloc with the tumor

DO NOT dissect the structures as tumor spillage is possible

# OBSTRUCTING COLON CANCER SURGICAL OPTIONS

1. Resect the colon cancer and do primary anastomosis (1 surgery)

#### 2. Two stage procedure

- Resect the colon cancer, staple off the distal end and bring the proximal end as an end colostomy (Hartmann's procedure) (1st surgery).
- After 6-8 weeks, take down the colostomy and do anastomosis (2nd surgery)

#### 3. Three stage procedure

- Do proximal loop colostomy (1st surgery)
- Prep the bowel and do colon resection and do anastomosis (2<sup>nd</sup> surgery)
- After 6-8 weeks, take down the colostomy (3<sup>rd</sup> surgery)
- 4. Resect the cancer and the entire proximal colon and do anastomosis of ileum to the distal end (1 surgery)
- 5. Resect the colon cancer, do an on-table colon wash-out and do primary anastomosis (1 surgery)

# OBSTRUCTING COLON CANCER SURGICAL APPROACH

 Obstructing right colon or transverse colon can be managed with right hemicolectomy or extended right hemicolectomy

#### Staged procedure :

- Is done for obstructing cancer in stages
- Currently, most surgeons do a 2-stage procedure or a 1-stage procedure.
- Colonic stenting across the tumor can be done
  - as a palliative measure
  - allows transient relief of obstruction and do bowel prep prior to definitive surgery
- Do metastatic work up when the condition permits
- Rule out synchronous cancers when appropriate

# PERFORATED COLON CANCER SURGICAL APPROACH

- Present with peritonitis
- Goal of treatment
  - remove the diseased segment of colon
  - prevent ongoing peritoneal contamination
- Surgical procedure is
  - resect the colon cancer, staple off the distal end and bring the proximal end as an end colostomy (Hartmann's procedure)
  - thorough peritoneal lavage
- Associated with high rate of local recurrence and overall low survival

PERFORATED
COLON
CANCER = BAD
PROGNOSIS

## **SURGERY FOR RECTAL CANCER**

	LAR	LAR with CAA	<u>APR</u>	TAE
Indication	<ul><li>Upper &amp; middle rectal cancer</li><li>Some low rectal cancers</li></ul>	• Low rectal cancer with no sphincter involvement	<ul> <li>Low rectal Ca too close to sphincter</li> <li>Anal sphincter involved</li> <li>Poor pre-op sphincter control</li> </ul>	• Small mobile cancer with no high risk features upto 8cm from anus and not involving muscularis & LN
Approach	Abdomen	Abdomen (perineum, only for anastomosis)	Abdomen and perineum	Transanal
Specimen	Sigmoid colon & rectum	Sigmoid colon & entire rectum	Sigmoid colon, rectum & anus	Only the tumor
Anastomosis	Descending colon to rectum	Descending colon to anal canal	None	None
Anal Sphincters	Preserved	Preserved, may need temporary stoma	Excised, hence needs permanent stoma	Preserved

LAR: low anterior resection CAA: coloanal anastomosis TAE: transanal excision

APR: abdomino-perineal resection

### **SURGERY FOR COLON & RECTAL CANCER**

- Palliative intervention
  - Intraluminal stenting
  - Balloon dilatation
  - Endoscopic laser ablation



- May be used in obstruction and thus avoid an emergent surgery
- Permits colon prep prior to elective surgery

## **COLON & RECTAL CANCER**

### POST-OP FOLLOW UP

- History and Physical
  - every 3-6 months x 2 years, then
  - every 6 months for a total of 5 years
- CEA
  - every 3-6 months x 2 years, then
  - every 6 months for a total of 5 years
  - only for T2 or greater lesions
- Colonoscopy
  - in 1 year
  - repeat in 1 year if abnormal
  - every 2-3 years if normal
  - if none was done due to an obstructing lesion, do in 3-6 months post-op
- CT of Chest/Abdomen/Pelvis annually for patients with high risk features
  - lymphovascular invasion
  - perineural invasion
  - poorly differentiated

60-75% of recurrences occur within 2 years of surgery, hence follow up is rigorous during that period

- Is the surgical construction of an opening connecting an internal organ to the surface of the body
- Usually done for the purpose of
  - removing waste materials from the body (colostomy, ileostomy, nephrostomy, etc...)
  - for tube feeding (gastrostomy, jejunostomy, etc...)
- Different techniques to create an ostomy, depends on many factors
- For removing waste from the GI tract, a portion of the colon or ileum is brought to the skin surface and turned back on itself like a cuff, thus creating an opening on the abdomen called a **stoma**.
- Stoma has no nerve endings, but has blood vessels
- Creation of stoma brings about changes
  - loss of bowel control
  - changed density and content of body waste
  - and many more changes

- Stoma differ by location
  - Colostomy: stoma made in the colon
  - <u>Ileostomy</u>: stoma made in the ileum
- Stomas differ by construction:
  - End stoma: the bowel is completely transected with one end brought to the surface, hence there is complete diversion of stool
  - Loop stoma: the entire loop of bowel is brought to the skin surface and opened
    - there are two openings one from the proximal bowel and other from the distal
    - 'spill-over' into the distal bowel is possible hence questionable complete diversion (but never an issue in most situations)
  - Double-barrel stoma: bringing both ends of the bowel to the skin surface as two separate stomas
- Stomas are also classified as
  - Temporary:
    - to decompress an obstructed distal colon, usually done on an emergency basis
    - to permit healing of a fistulous tract or acute inflammatory process or an anastomosis distal to the ostomy. This helps to divert the fecal stream.
  - Permanent:
    - with loss of sphincter function (either surgically or otherwise)
    - with certain disease conditions

- When an end stoma is created, the contents of the distal segment of the bowel (usually mucous or any retained stool) needs to be evacuated through the anus.
- When the distal end of the transected bowel is brought to the skin surface, it is called a **mucous fistula**, as it provides a vent for the mucous secreted into the bowel lumen
- If there is any obstructive lesion in the distal segment which is not resected, then
  - a loop ostomy should be created and not an end stoma

or

- a mucous fistula should be created to vent the distal segment

## Colostomy

- Ascending or Transverse or Descending or Sigmoid
- End or Loop
- Temporary or Permanent

## Cecostomy

- Generally not very effective in decompressing the large bowel
- Has much morbidity, hence not very popular
- 'Blow-hole' cecostomy the cecum is brought to the skin surface and a stoma is created
- Tube cecostomy a tube is introduced into the cecum and brought out through the skin
  - Done for colonic pseudo-obstruction (Ogilvie's syndrome)
  - When no longer needed, the tube can be pulled and the wound heals

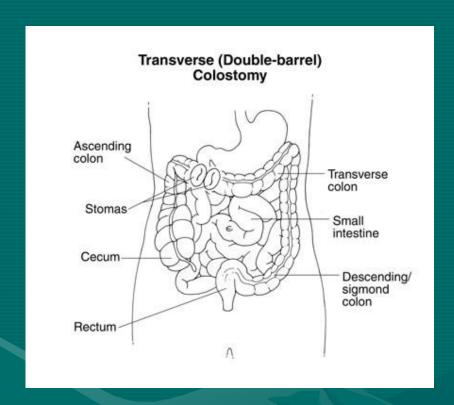

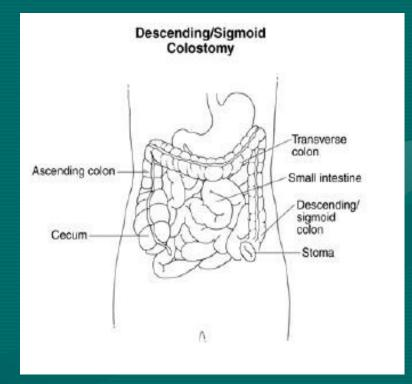

The transverse colostomy is a loop colostomy, while the descending/sigmoid colostomy is an end colostomy

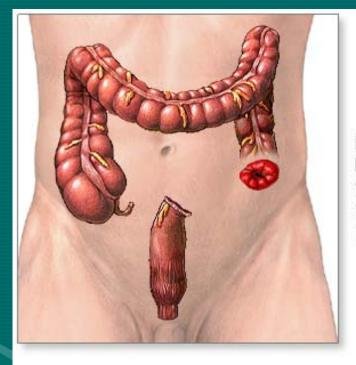

Healthy bowel tissue is stitched to the abdomen (colostomy)



This is the typical <u>Hartmann's procedure</u> – part of the colon is resected, the distal end is closed and the proximal end is fashioned as an end colostomy. Colonic continuity can be re-established once the disease process is adequately treated.



Construction of an end colostomy

### Loop ileostomy

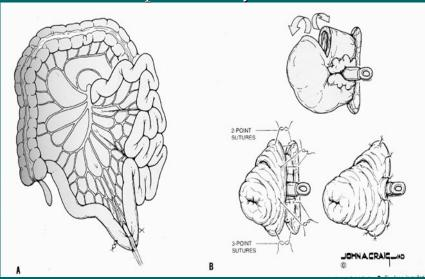

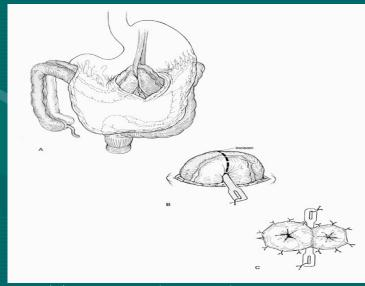

Transverse loop colostomy

### End ileostomy

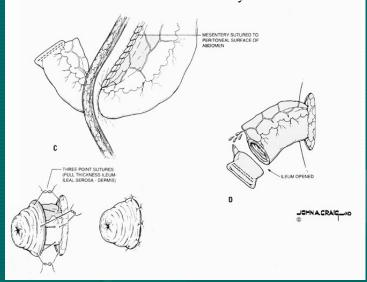

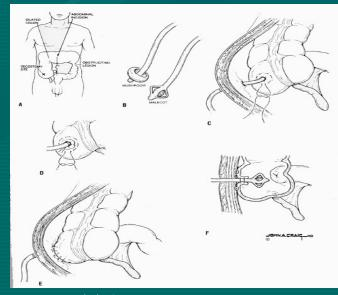

Tube cecostomy

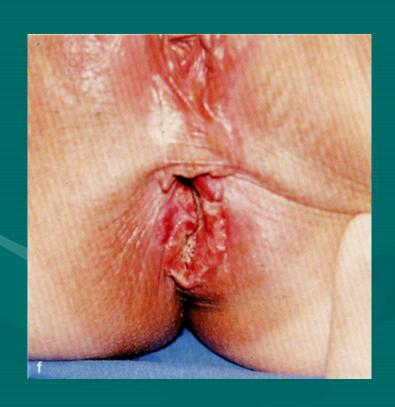

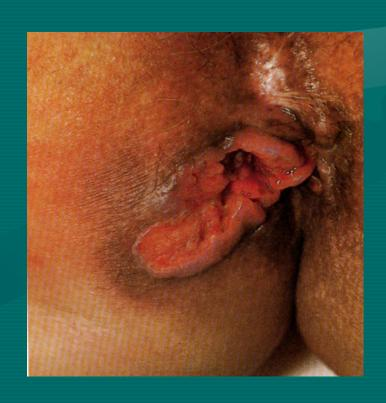

## ANORECTAL ANATOMY

- Anal canal extends from the upper level of the puborectalis/levator muscles to the anal verge.
- Anal verge is at the intersphincteric groove the groove between the lower end of the internal sphincter and the external sphincter
- Anal margin extends laterally from the anal verge for a distance of 5 cm.

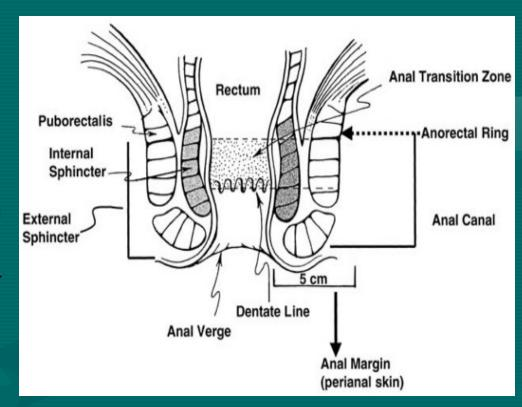

- Anal cancer is uncommon.
  - 1.6% of all digestive system malignancies in the US.
- Increased incidence
  - female gender
  - infection with human papillomavirus (HPV)
  - higher number of sexual partners during their lifetime
  - genital warts
  - cigarette smoking
  - receptive anal intercourse
  - infection with human immunodeficiency virus (HIV)
- Thus, from an etiologic standpoint, anal cancer is more similar to genital malignancies than it is to GI tract cancers.

### Lymphatic Drainage

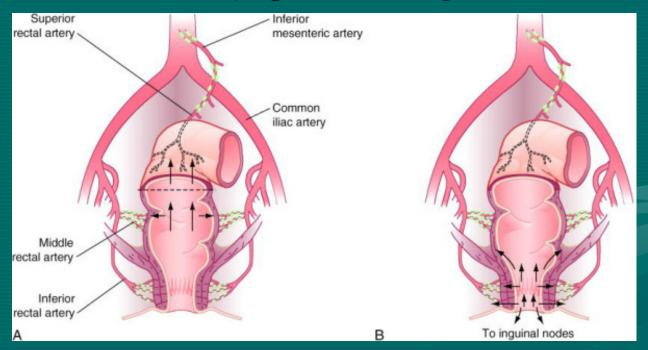

- Lesions in the low rectum and anal transition zone generally spread to superior rectal nodes (then to inferior mesenteric nodes) and laterally to internal iliac nodes.
- Lesions above the dentate line drain to internal pudendal, obturator, or internal iliac nodes (i.e. laterally) or to the superior rectal nodes (i.e. superiorly).
- Lesions from the dentate line to the anal verge drain to the inguinal lymph nodes primarily, but can drain laterally or superiorly as well.
- Perianal tumors drain into the inguinal region.

### Classification

- Malignant tumors of anal canal
  - Epidermoid carcinoma: 80%
  - Adenocarcinoma : 15%
  - Melanoma : 2-4%
  - Other: 2-3%

### Note:

- Epidermoid Carcinoma includes
  - Squamous cell Ca most common
  - Basaloid Ca
  - Cloacogenic Ca
  - Basosquamous Ca
  - Transitional cell Ca

- Malignant tumors of anal margin
  - Squamous cell carcinoma (most common)
  - Melanoma
  - Basal cell carcinoma
  - Verrucous carcinoma
  - Kaposi's sarcoma
- Potentially Malignant Lesions of anal margin
  - Bowen's disease
  - Paget's disease
  - Leukoplakia
  - Condylomata acuminata

Whenever you hear about <u>anal cancer</u>, think of <u>Squamous cell</u> <u>carcinoma</u>, as it the most common type

# ANAL CANAL CANCER CLINICAL FEATURES

- Rectal bleeding 50%
  - most common initial symptom of squamous cell carcinoma (SCC) of anus
- Pain or the sensation of a rectal mass 30%
- No tumor related symptoms 20%
- May be falsely attributed to hemorrhoids, and may delay the diagnosis
- Tumors of the anal margin, may present with
  - anal pruritus
  - bleeding erythematous eczematoid plaque
  - typical examples are Bowen's disease and Paget's disease

# ANAL CANAL CANCER MANAGEMENT

- Delay in diagnosis is due to
  - Similar complaints for both benign and malignant lesions
  - Patient (and physician too) attributes to hemorrhoids
- Clinician must maintain a high index of suspicion
- Do EUA and biopsy if indicated
- Malignant lesions of the anal margin
  - Are less invasive than those of the anal canal
  - Anal margin cancer behaves like skin cancer

# ANAL CANAL CANCER **MANAGEMENT**

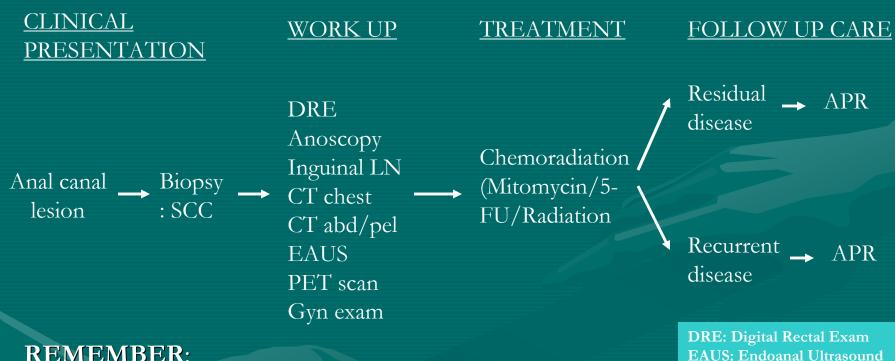



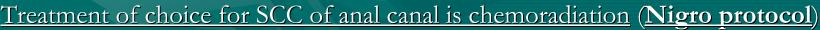

Treatment of adenocarcinoma of anal canal is APR vs chemoradiation.

Include bilateral inguinal nodes for radiation for lesions >5cm or if nodes are positive.

Recurrent/residual disease in the groin requires groin dissection.

Inguinal node positivity is determined by FNA or biopsy

# ANAL MARGIN CANCER MANAGEMENT

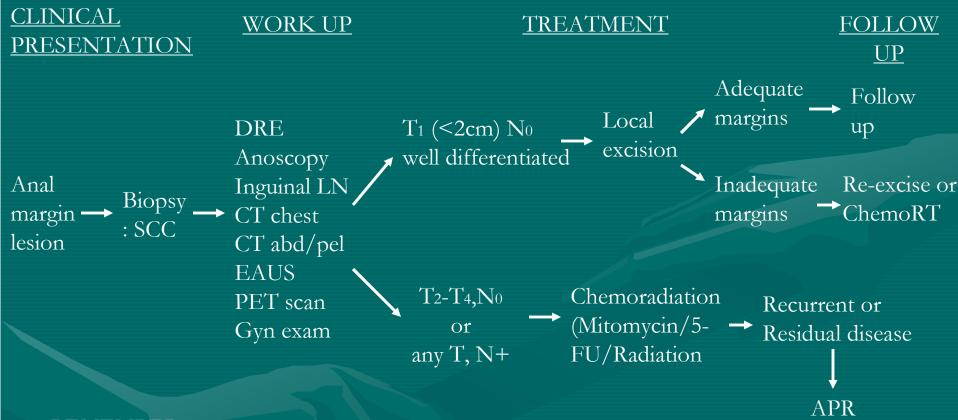

#### **REMEMBER**:

Treatment for anal margin cancer is like skin cancer (wide excision vs chemoRT)

Local excision is with 1 cm margin

Include bilateral inguinal nodes for radiation.

Recurrent/residual disease in the groin requires groin dissection.

### Differential Diagnosis

- Colon/rectal cancer Most common cause in the U.S (85%)
- Volvulus sigmoid volvulus, cecal volvulus
- Diverticulitis may be the 2<sup>nd</sup> common cause in the U.S
- Hernia
- Fecal impaction
- Stricture (ischemic etiology or anastomotic stricture after colon resection)
- Ischemic bowel
- Intussusception
- Colonic pseudo-obstruction (Ogilvie's disease)
- Inflammatory bowel disease (UC, CD)
- Metastatic or extracolonic malignancy (extrinsic obstruction)
- Foreign body

# Important

**Note**: It is **extremely unlikely** that colon obstruction would be due to adhesions

### Clinical Features

- The typical presenting complaints of LBO are
  - abdominal pain
  - abdominal distention
  - obstipation
  - vomiting usually late and may be feculent
- Symptoms depend on the cause, onset, degree of obstruction, comorbidities
  - obstruction associated with a volvulus can develop rapidly
  - obstruction from cancer tends to be gradual, with altered bowel habits and weight loss

### Clinical Features

- Physical Exam
  - Dehydration especially in advanced cases
  - Abdominal distention, tenderness, altered bowel sounds



- Significant fever or tachycardia <u>THINK</u> of the possibility of gangrene and perforation
- Peritonitis THINK of perforation/gangrene
- Palpable abdominal mass may represent a tumor, an abscess, or distended bowel
- Look for abdominal scars and hernias
- Rectal exam to look for
  - an obstructing rectal mass
  - large volume of hard stool in the rectal vault consistent with fecal impaction

### Diagnostic Strategies

- A distended colon is the hallmark of LBO
- Small bowel may be distended as well if the ileocecal valve is incompetent



- Cecal diameters exceeding 12 cm are of concern because this finding is associated with a higher risk of perforation.
- The actual location and cause of the LBO is not usually evident on plain films.
- CT is good in determining the cause of the obstruction such as diverticular abscess or intussusception.
- CT is typically less helpful in pseudo-obstruction

Note the dilated colon with no air in the rectum, suggesting LBO

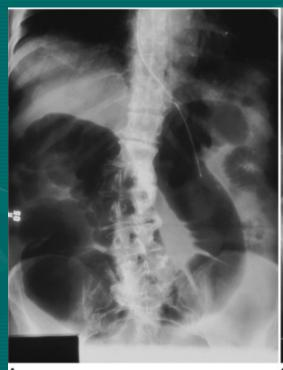

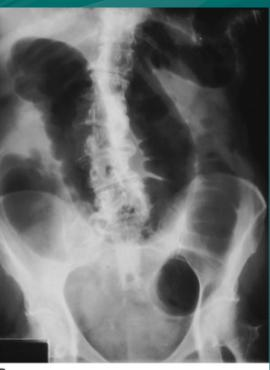

### Always look at the cecal diameter

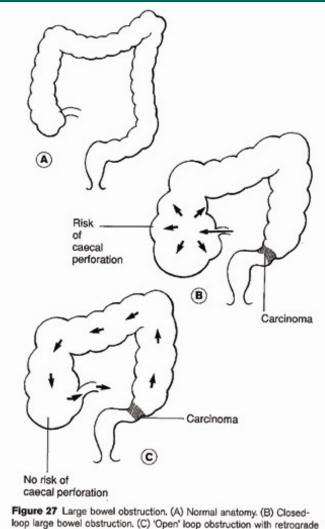

decompression of the colon into the small bowel.

- Obstructed colon progressively distends while small bowel continues to pour its contents to thru the IC valve
- If IC valve is incompetent
  - Retrograde decompression of colon occurs
- If IC valve is competent

This is BAD

- Closed-loop obstruction occurs
- Massive & rapid colonic distention occurs
- Cecum, which is thin walled is likely to perforate

Laplace's Law: Pressure x Radius

**REMEMBER**: Wherever the obstruction is in the large bowel, the cecum bears the maximal tension and is the area likely to perforate

### Management

- Fluid resuscitation and electrolyte replacement
- NPO, NG tube, Foley catheter
- Antibiotics if gangrene or perforation is suspected
- Do labs, radiology studies, EKG, etc...
- Proctoscopy or flexible sigmoidoscopy or colonoscopy as indicated
- DONOT FORGET other comorbid conditions

### THE QUESTIONS AT THIS POINT ARE:

- 1. WHAT IS THE ETIOLOGY OF THE LARGE BOWEL OBSTRUCTION?
- 2. DOES HE/SHE NEED AN EMERGENT SURGERY?

### Management

- Emergent surgery is indicated
  - in complete obstruction

#### OR

- if there is peritonitis, or ischemia or perforation
- Always get consent for a possible stoma
- Surgical options depend on
  - the cause and location of the obstruction
  - peritoneal contamination
  - condition of the proximal colon
  - concomitant disease
  - patient's status
  - surgeon's operative skills
- If emergent surgery is not indicated, admit and plan further line of action

# LARGE BOWEL OBSTRUCTION SIGMOID VOLVULUS

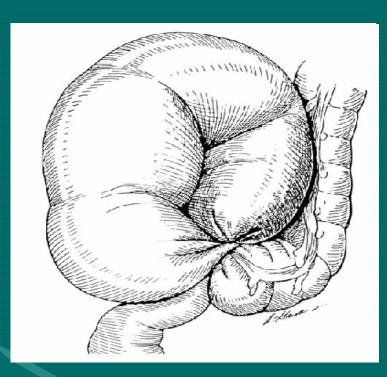

Sigmoid volvulus accounts for 65-75% of all cases of colonic volvulus

- The torsion occurs around the mesosigmoid
- The torsion leads to a partial or complete <u>closed loop obstruction</u>
- Increased incidence noted in
  - institutionalized patients
  - neuropsychiatric conditions
  - treated with psychotropic drugs
- possibly as a result of alterations in colonic motility
- Increased incidence in 3<sup>rd</sup> world
  - attributed to a high fiber diet

# LARGE BOWEL OBSTRUCTION SIGMOID VOLVULUS

### Predisposing Factors

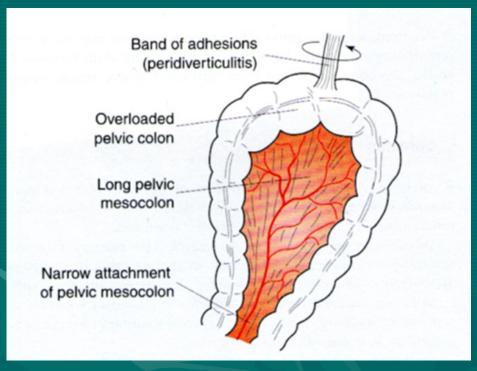

- Exact precipitator of an acute episode of volvulus is not clear.
- Chronic constipation has been associated with volvulus
- No association with prior surgery
- can be associated with ischemia caused by either
  - mural ischemia associated with increased tension of the distended bowel wall
  - arterial occlusion caused by torsion of the mesenteric arterial supply

# LARGE BOWEL OBSTRUCTION SIGMOID VOLVULUS

- may present as acute or subacute intestinal obstruction
- signs and symptoms indistinguishable from those caused by cancer of the distal colon
- usually a sudden onset of severe abdominal pain, vomiting, and obstipation
- abdomen is usually <u>markedly distended</u> and tympanitic
- NEEDS URGENT LAPAROTOMY
  - Fever
  - tachycardia
  - peritonitis
  - leukocytosis
  - metabolic acidosis

suggest ischemia or perforation



# SIGMOID VOLVULUS

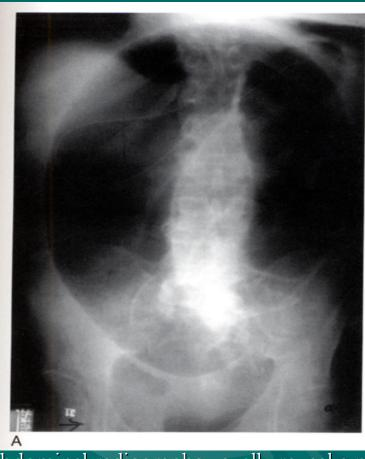

Abdominal radiographs usually reveal a markedly dilated colon lacking in haustral markings. On plain radiograph, a sigmoid volvulus may look like a "bent inner tube" or an "omega" or an "inverted U-shaped loop" with the convexity pointing to the right upper quadrant

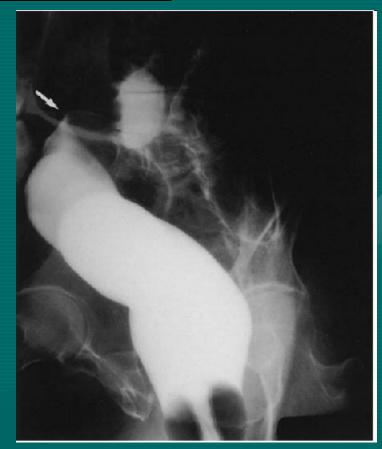

Water soluble contrast enema showing 'bird beak' deformity at the point of obstruction

## **SIGMOID VOLVULUS**

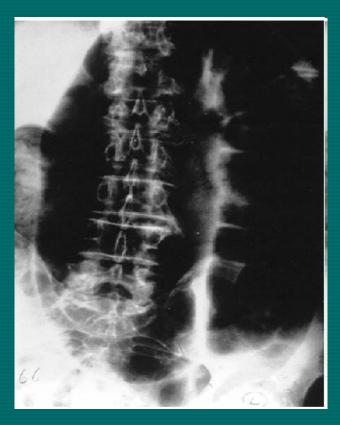

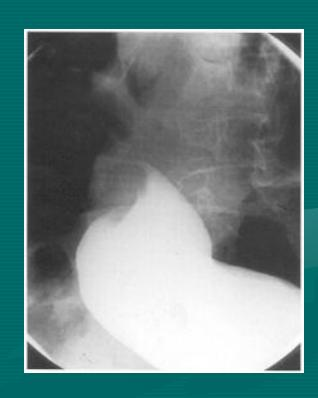

"Bent inner tube" or "Omega" or "Inverted U-shaped loop" on plain abdominal X-ray, THINK of SIGMOID VOLVULUS

Dilated colon with the convexity pointing to the right upper quadrant -> SIGMOID VOLVULUS

"Bird beak" deformity on contrast enema -> SIGMOID VOLVULUS

"Bird beak" deformity on Ba swallow \_\_\_ ACHALASIA CARDIA

# LARGE BOWEL OBSTRUCTION SIGMOID VOLVULUS

Appropriate resuscitation



- If signs of ischemia are present
  - needs emergent laparotomy
- If no signs of ischemia,
  - attempt decompression with a proctoscope or flexible sigmoidoscope



### If decompression is unsuccessful

- needs emergent laparotomy
- If decompression is successful,
  - place a rectal tube for 2-3 days
  - optimize the patient's clinical status
  - prep the bowel
  - do sigmoid resection on the same admission
- Recurrence rates after endoscopic decompression, but without surgery is as high as 90%

# LARGE BOWEL OBSTRUCTION INTUSSUSCEPTION

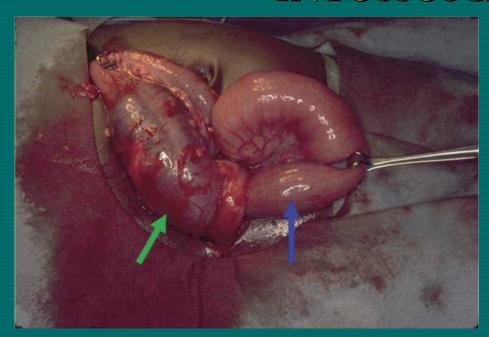

Intraoperative photograph of a patient with an ileocolic intussusception. The ileum (intussusceptum, *blue arrow*) is seen entering the ascending colon (intussuscipiens, *green arrow*).

- Intussusception is the telescoping of one portion of the intestine into the other and is the most common cause of intestinal obstruction in early childhood
- A lesion ("lead point") changes the motility of the intestine and allows a proximal segment to invaginate into a more distal segment
- Blood supply can be compromised.
- Edema due to the intussusception leads to mechanical obstruction of the bowel

# LARGE BOWEL OBSTRUCTION INTUSSUSCEPTION

- Intussusception in adults is rare.
- 90% of adults with intussusception, has a pathologic lesion, serving as the 'lead point'.
- In the colon most of the lesions are malignancies.
- Intussusception in adults is often unsuspected
- Abdominal pain, vomiting, bleeding, and constipation.
- Abdomen may be distended, bowel sounds are often decreased.
- A mass is seldom palpated

# LARGE BOWEL OBSTRUCTION INTUSSUSCEPTION

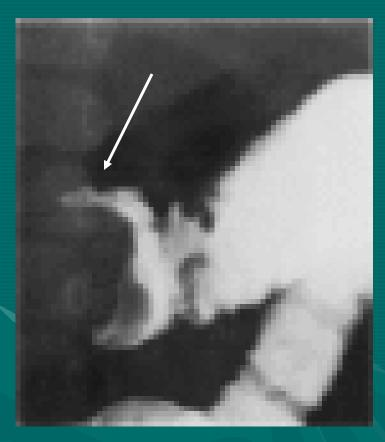

Treatment is <u>ALWAYS surgical</u>

<u>resection in adults</u> because there is a pathological lesion almost all the time.

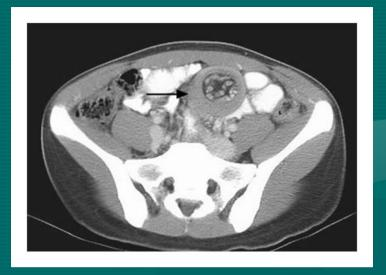

Note the
"bowelwithinbowel"
appearance
(arrow)

- Plain X-ray intestinal obstruction
- CT/US may aid in diagnosis
  - appears as a "donut" or a "target"
- Ba enema
  - 'claw sign' or 'meniscus sign'
  - only diagnostic, not therapeutic

#### **COLONIC PSEUDO-OBSTRUCTION**

- Pseudo-obstruction, also called <u>Ogilvie's syndrome</u>, is defined as LBO in which no obstructing lesion can be identified.
- Painless colonic dilation and abdominal distention
- With abdominal tenderness, think of ischemia/perforation
- Usually found in elderly patients with significant acute comorbid conditions (CHF, CVA, CAD, CLD, DM, etc...)
- Typically patients have a history of significant trauma, spine or retroperitoneal surgery, severe electrolyte disturbances, hypoxia, uremia, or narcotic exposure.
- Exact mechanism is unknown, thought to be due to sympathetic overactivity or interruption of parasympathetic activity

#### **COLONIC PSEUDO-OBSTRUCTION**

#### Management:

- <u>ALWAYS rule out mechanical</u>
   <u>obstruction</u> (gastrograffin enema or colonoscopy)
- Plain X-ray of abdomen
  - colonic dilatation
  - look at the cecal diameter

#### Treatment:

- Supportive care and removal of possible precipitants
- Pharmacologic agents or gentle enemas may stimulate colonic motility
- Colonoscopic decompression
- Surgery
  - cecostomy
  - colon resection

IS A DIAGNOSIS OF EXCLUSION

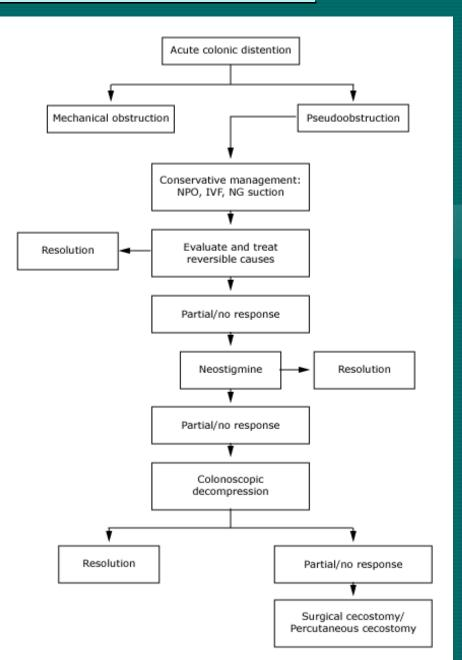

# INFLAMMATORY BOWEL DISEASE Crohn's Disease & Ulcerative Colitis

#### **DEFINITIONS OF SEVERITY**

#### Mild to moderate disease:

 Ambulatory patients able to tolerate an oral diet without dehydration, toxicity, abdominal tenderness, mass, or obstruction

#### • Moderate to severe disease:

- Patients who have failed treatment for mild to moderate disease
- patients with prominent symptoms such as fever, weight loss, abdominal pain and tenderness, intermittent nausea or vomiting, or anemia

#### • Severe-fulminant disease:

- persisting symptoms despite treatment with steroids or immunomodulators
- patients presenting with high fever, persistent vomiting, intestinal obstruction, rebound tenderness, cachexia, or an abscess

#### • Remission:

- asymptomatic either spontaneously or after medical or surgical intervention.
- patients requiring steroids to remain asymptomatic are not considered to be in remission

- Three principal patterns:
  - primarily inflammatory, which may evolve into either
  - primarily stenotic or obstructing

or

- primarily **penetrating or fistulizing**
- These different clinical patterns dictate different therapeutic approaches.

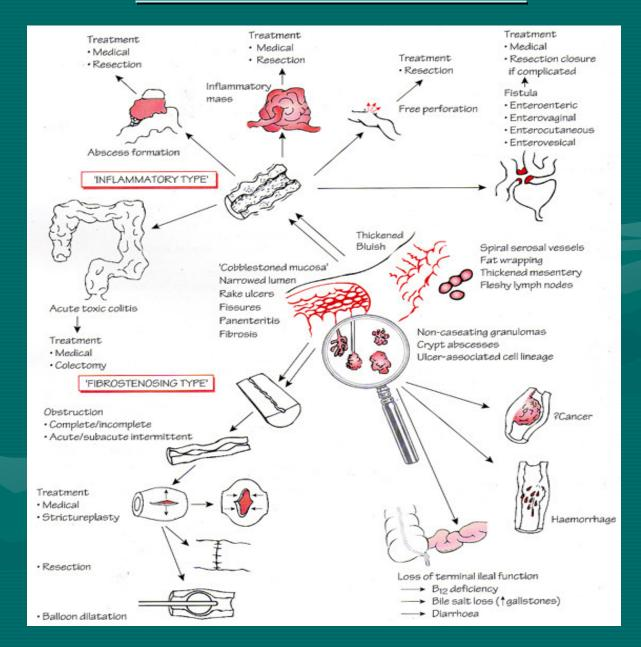

Multiple small bowel strictures

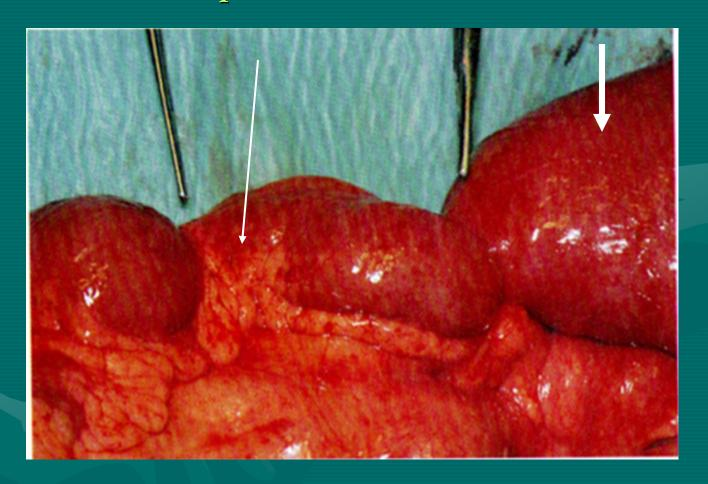

Thin arrow points to the 'creeping' fat (mesenteric fat creeping onto the bowel wall) Bold arrow points to the dilated small bowel proximal to the stricture

## **CROHN'S COLITIS**

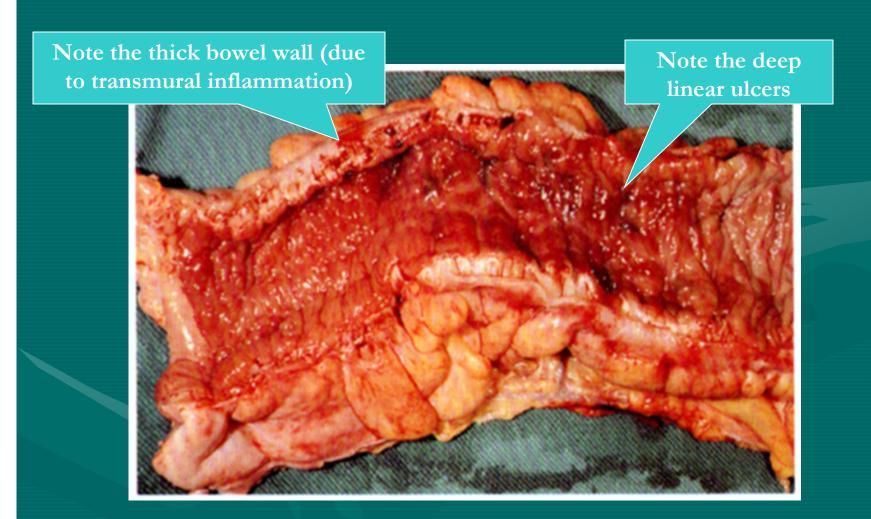

#### Ileocolic resection & Stricturoplasties

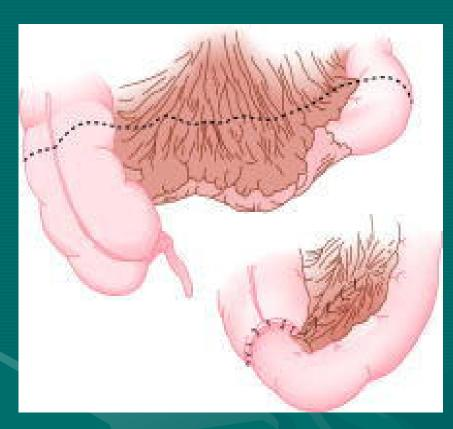

<u>Ileocolic/Ileocecal resection</u> – Resection of the terminal ileum, ileocecal valve, cecum, with/without ascending colon for Crohn's disease of the terminal ileum. Intestinal continuity is restored by end-to-end anastomosis.

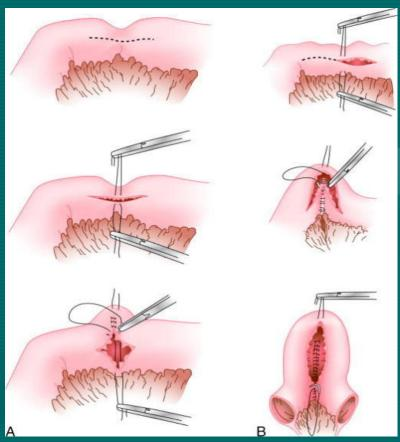

- **A.** Technique of short strictureplasty in the manner of a Heineke-Mikulicz pyloroplasty.
- **B.** For longer strictures, strictureplasty may be performed in a manner similar to Finney pyloroplasty.

#### Stricturoplasty

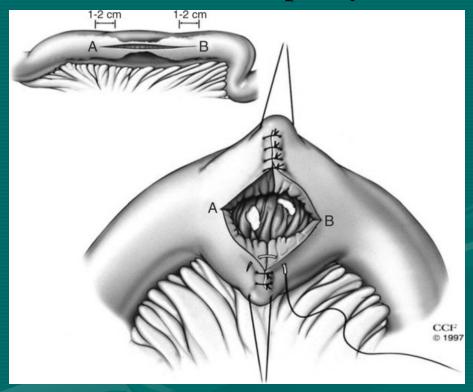

- Stricturoplasty open the stricture longitudinally and suture it transversely
- Stricturoplasty does not require bowel resection, thus preserves bowel length
- Multiple stricturoplasties can be performed unless the strictures are close to each other
- Do not do stricturoplasty in malignant strictures or if there is active infection in that area

## CROHN'S COLITIS

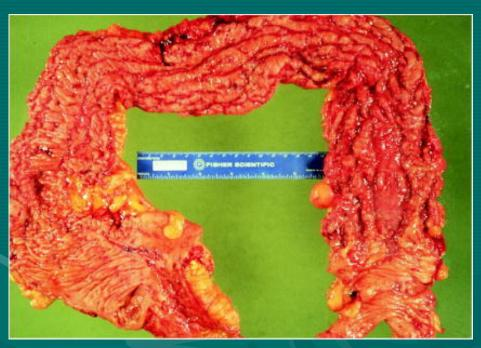

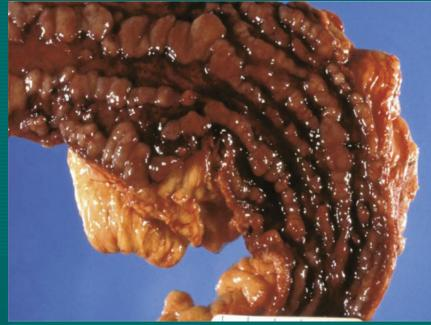

Linear ulceration of the mucosa, giving appearance of "railroad track" or "bear claw ulcers."

#### INFLAMMATORY BOWEL DISEASE

Treatment Pyramid

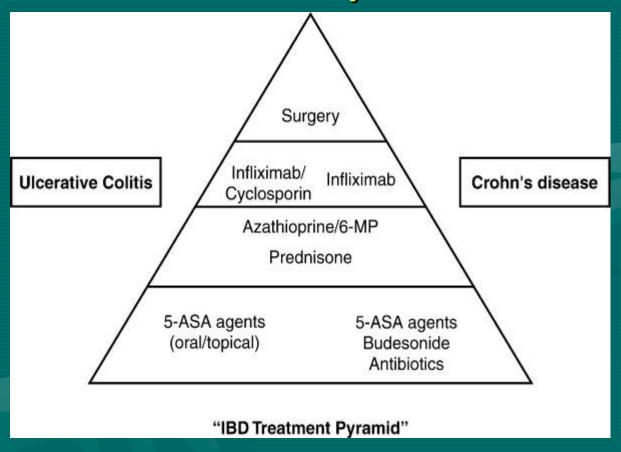

The broad treatment strategy is not much different for both UC & CD

The goal of treatment in IBD: Remission, not cure

#### INFLAMMATORY BOWEL DISEASE

#### Treatment Strategy

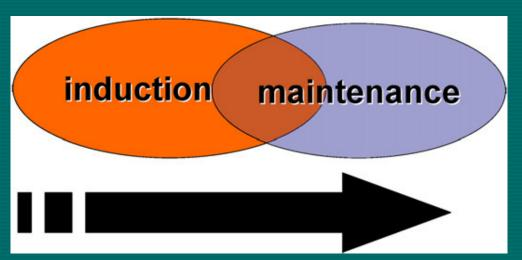

- Overlapping induction and maintenance therapy in IBD.
- Goal of IBD Therapy: Remission.

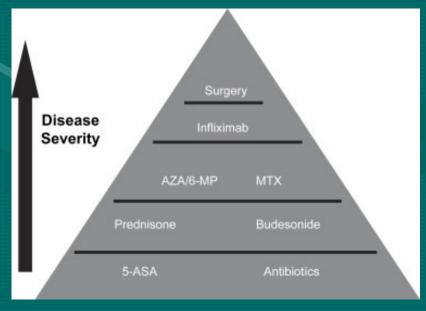

 Crohn's disease: traditional "step-up" therapeutic pyramid.

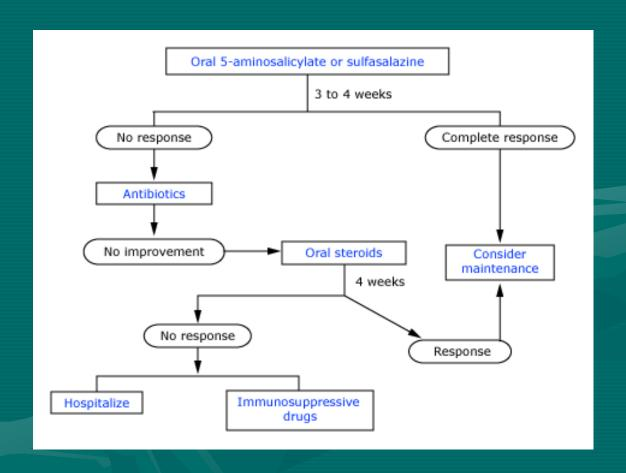

Overview of the medical therapy of Crohn's disease

#### Surgery

- The most common indication for surgery is disease activity that has been intractable (which is hard to define) to medical therapy.
  - persistent/progression of symptoms despite adequate medical therapy
  - dependence upon high dose steroids to maintain remission
  - significant treatment-related complications and side effects
- Colitis/ileo-colitis/ileitis not responding to therapy
- Obstruction (eg: small bowel strictures)
- Unequivocal dysplasia in patients with long-standing colitis
- Suspicion of a malignant stricture
- Fistula not responding to medical therapy
- Toxic colitis/megacolon
- Intra-abdominal abscesses (which are most likely due to severe disease or 'walled off' perforation)
- Perianal disease (may require surgical drainage)

#### **Treatment Algorithm**

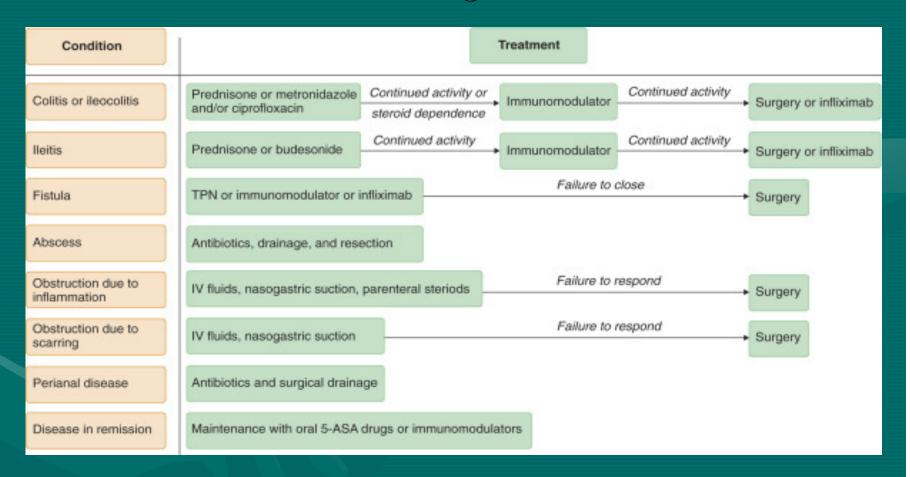

ASA = aminosalicylic acid IV = intravenous TPN = total parenteral nutrition.

## PERIANAL CROHN'S DISEASE

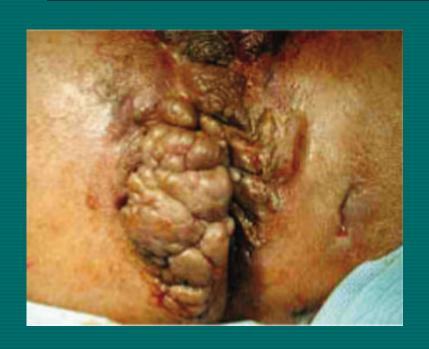

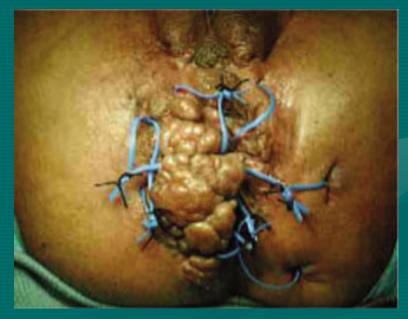

Crohn's perineum with fistula in ano showing placement of multiple <u>draining</u> setons – draining setons (blue in color) keep the fistula tracks open and prevents accumulation of pus

Note that these are draining setons (tied loosely) and not cutting setons

<u>Cutting setons</u> are sometimes used for the regular fistula-in-ano to cut through the fistula slowly (tied tightly to cut through the muscles over a period of time)

#### Keys to Surgery for Crohn's Disease

- Adequate medical management is essential before elective surgery.
- 75% of patients will need surgery, and 50% of them will have a recurrence after initial surgery.
- Laparoscopic surgery is most feasible for small bowel resection, ileocolic resection, and stoma procedures.
- Crohn's disease is incurable, but surgery, when necessary, can restore function and improve quality of life.
- Avoid resection of normal bowel i.e. <u>anastomosis should be</u> <u>between macroscopically normal bowel ends</u> (not histologically normal bowel ends), because these patients may require bowel resection in future.
- Do stricturoplasty to preserve small bowel length.

## ULCERATIVE COLITIS Definitions

- <u>Ulcerative proctitis</u> refers to disease limited to the rectum.
- <u>Distal colitis or proctosigmoiditis</u> is used when the inflammatory process extends into the mid-sigmoid colon, usually reachable by the flexible sigmoidoscope.
- <u>Left sided colitis</u> for disease extending to but not beyond the splenic flexure
- Extensive colitis is defined as disease that extends beyond the splenic flexure but not as far as the cecum
- <u>Pancolitis</u> is used when the inflammatory process extends to the cecum

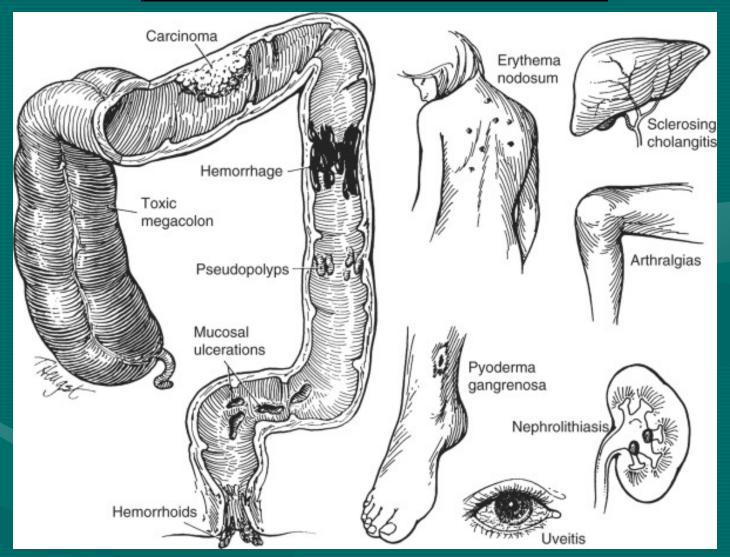

Manifestations of ulcerative colitis in the colon and rectum.

Extracolonic disorders occur in more than 60% of children with ulcerative colitis

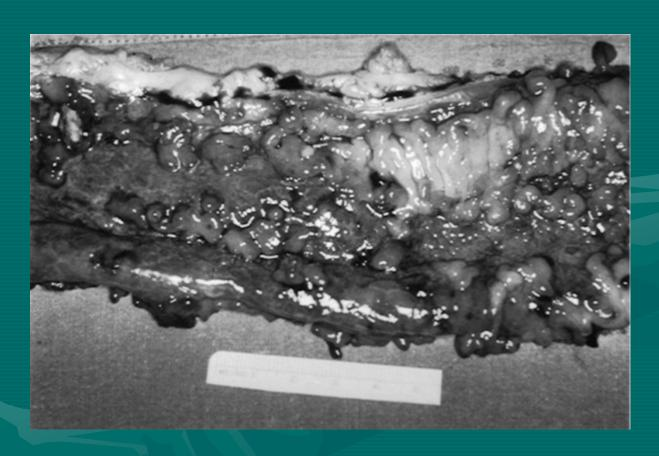

- Open segment of the left colon from patient with chronic UC
  - Note the presence of large pseudopolyps and the absence of normal mucosal folds

Barium enema radiograph from a young girl with chronic ulcerative colitis.

#### Note the

- shortening of the colon
- loss of haustral markings,
- gives the colon a characteristic "lead-pipe" appearance.

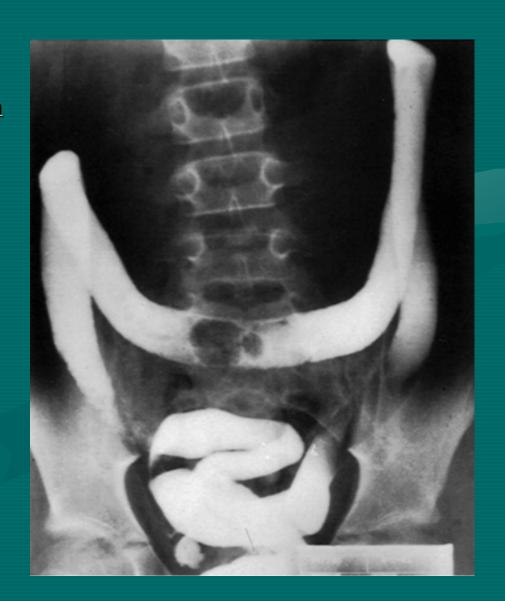

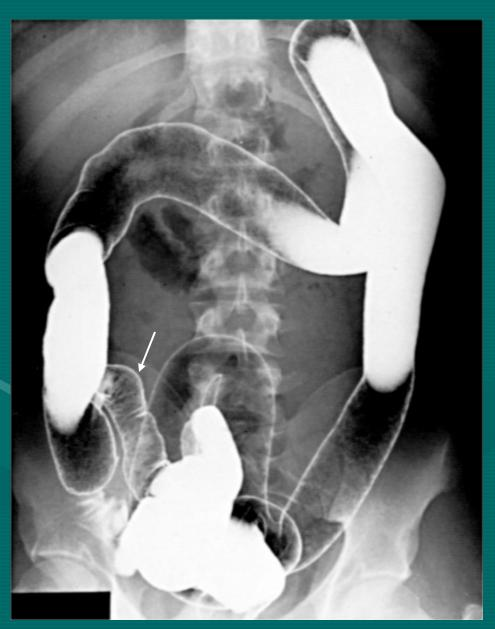

A double-contrast barium enema in a patient with long-standing ulcerative colitis indicated by a marked loss of haustration ("lead-pipe" appearance).

The mucosa is finely granular throughout the colon, consistent with mildly active disease. The terminal ileum *(arrow)* is normal.

#### TOXIC MEGACOLON

#### How do you diagnose toxic megacolon?

- Radiographic evidence of colonic distension
  - Transverse colon diameter of >6cm
- PLUS at least three of the following:
  - Fever  $>38^{\circ}C$
  - Heart rate >120 beats/min
  - Neutrophilic leukocytosis>10,500/microL
  - Anemia
- PLUS at least one of the following:
  - Dehydration
  - Altered sensorium
  - Electrolyte disturbances
  - Hypotension

- Clinically these patients have
  - > 10 bowel movements/day
  - continuous bleeding
  - increased transfusion requirements
  - hypoalbuminemia
  - abdominal distention
  - abdominal tenderness
  - signs of systemic sepsis
- Without any colonic distention, it is referred to as toxic (fulminant) colitis

THESE PATIENTS ARE VERY SICK & REQUIRE ICU CARE

#### TOXIC MEGACOLON

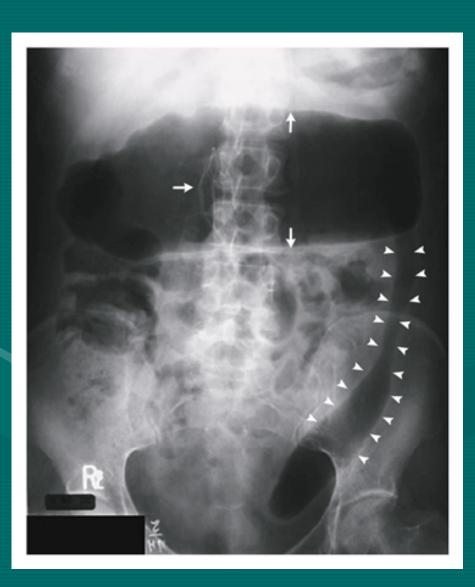

- Patient with history of ulcerative colitis presented with abdominal pain and bloody diarrhea.
- The abdominal examination revealed a distended and mildly tender abdomen with hypoactive bowel sounds.
- Plain films of the abdomen showed two characteristic features of ulcerative colitis
  - megacolon, with the transverse colon (normal diameter up to 6 cm) dilated to the height of 2.5 vertebrae (vertical arrows)
  - burned-out chronic colitis, with the left side of the colon showing foreshortening and a <u>loss of haustra</u> (arrowheads).

## <u>ULCERATIVE COLITIS</u> TOXIC MEGACOLON – Treatment

- Main goal is to reduce the severity of colitis in order to restore normal colonic motility and decrease the likelihood of perforation.
- Initial therapy is medical, may prevent surgery in up to 50%
- Surgical consult should be obtained at admission, and the patient should be evaluated daily by both the medical and surgical teams
- Medical treatment:
  - ICU care
  - NPO, IVF, correction of electrolytes, transfusion, AxR (for colon diameter)
  - IV steroids (mesalamine products are not useful at this time)
  - IV antibiotics
  - Frequent abdominal exams
- Surgery (subtotal colectomy with end ileostomy), if there is
  - free perforation, massive hemorrhage, increasing transfusion requirements,
     worsening signs of toxicity, and progression of colonic dilatation
  - no improvement in 48-72 hours

## ULCERATIVE COLITIS Treatment Algorithm

Condition	Treatment	
Proctitis	5-ASA enemas or 5-ASA suppositories or oral 5-ASA drugs or corticosteroid enemas Continued activity immunomodulators Colectomy	
Mild to moderate pancolitis	Oral 5-ASA drugs  Continued activity Prednisone  Continued activity or Steroid dependence  Immunomodulators or colectomy	
Severe or fulminant pancolitis	Parenteral steroids Cyclosporine or colectomy	
Disease in remission	Maintenance with oral 5-ASA drugs	

• Treatment algorithm for ulcerative colitis

## ULCERATIVE COLITIS INDICATIONS FOR SURGERY

#### **Urgent Surgery**

- Toxic megacolon
- Free colonic perforation
- Uncontrolled hemorrhage
- Fulminant ulcerative colitis

#### **Elective Surgery**

- Failure of medical management
- Intolerable side effects of medical therapy
- Development of dysplasia
- Evidence of carcinoma
- Colonic stricture
- Growth retardation in children

## ULCERATIVE COLITIS SURGICAL OPTIONS

#### **Emergency Procedure**

- Subtotal colectomy with end ileostomy
- Proctocolectomy with end ileostomy
- Loop ileostomy with colostomy (rarely done)

#### **Elective Procedure**

- Proctocolectomy with end ileostomy
- Subtotal colectomy with ileorectal anastomosis
- Proctocolectomy with Koch continent ileostomy (rarely done)
- Proctocolectomy with ileal pouch-anal anastomosis with or without diverting loop ileostomy

#### <u>ULCERATIVE COLITIS</u>

**SURGICAL OPTIONS** 



A - Subtotal colectomy and a Hartmann pouch with end (Brooke) ileostomy

B - Subtotal colectomy with ileorectal anastomosis.

C - Total proctocolectomy with end (Brooke) ileostomy

D - Total proctocolectomy with continent ileostomy (Koch pouch)

E - Restorative proctocolectomy with ileal pouch anal anastomosis

#### CROHN'S COLITIS vs. ULCERATIVE COLITIS

	<u>Crohn's Colitis</u>	<u>Ulcerative Colitis</u>
Mucosal lesions	Early: <u>Aphthous ulcers</u> are common	Microulcers are common
	Late: - "bear claw," linear, serpiginous ulceration	Pseudopolyps are more common
	- <u>cobblestoning</u> is another feature	
Distribution	- <u>discontinuous</u> and asymmetric	- <u>Continuous</u> , symmetric, and diffuse,
	- skipped segments with normal intervening mucosa	<ul><li>granularity or ulceration found</li><li>throughout the involved colon segments</li></ul>
Rectum	Completely or relatively spared	Typically <u>involves the rectum</u> with proximal involvement to a variable extent
Ileum	Often involved (≈75% of CD)	Not involved, except as "backwash" ileitis
Inflammation	<u>Transmural</u>	Mucosal (submucosa may be involved)
Serosal findings	Marked erythema and <u>creeping fat</u> (the latter is virtually pathognomonic)	Absent, except in severe colitis or toxic megacolon

#### CROHN'S COLITIS vs. ULCERATIVE COLITIS

	<u>Crohn's Colitis</u>	<u>Ulcerative Colitis</u>
Perianal disease	Prominent perianal findings - large anal skin tags - deep fissures - complex perianal fistulas & abscesses	Perianal findings are not prominent (any fissures or fistulas are uncomplicated
Strictures	Often present	Rarely present; suggestive of adenocarcinoma
Fistulas	Common such as perianal, rectovaginal, enterocutaneous, enterovesicular, etc,	Not present, except rarely for rectovaginal fistula
Granulomas	Present in 15-60% of patients (higher frequency in surgical specimens than in mucosal pinch biopsies)	Generally not present (microgranulomas may be associated with ruptured crypt abscesses)
Other histologic features	<ul> <li>Crypt abscesses may be present</li> <li>Focally enhanced inflammation, often on a background of normal mucosa is a hallmark</li> </ul>	<ul> <li>- <u>Crypt abscesses and ulcers</u> are the defining lesions</li> <li>- Ulceration on a background of inflamed mucosa</li> </ul>
Malignant potential	Present, less than UC	Present, higher than CD

## ULCERATIVE COLITIS EXTRAINTESTINAL MANIFESTATIONS

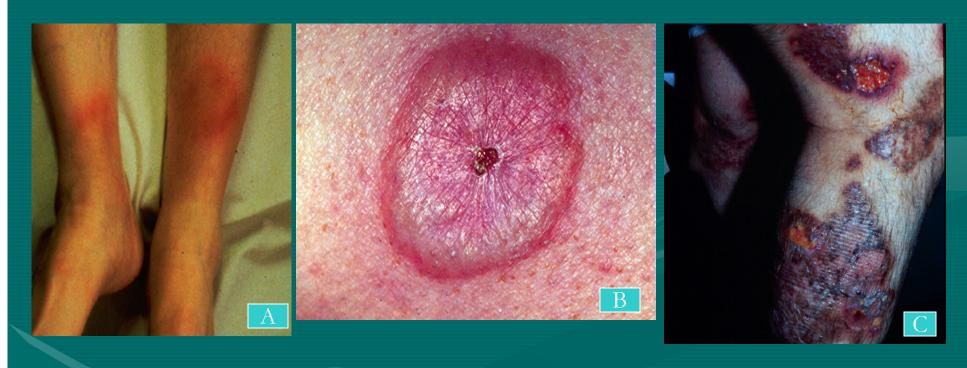

- A. Erythema nodosum: characteristic red nodular areas on the shins
- B. Pyoderma gangrenosum: early lesion presents as a pustular and violaceous plaque with incipient breakdown
- c. Multiple active and healing lesions of pyoderma gangrenosum

# DO THE QUESTIONS

- Unusual presentation:
  - Lower extremity joint infection with enteric pathogens
  - Adnexal mass
  - Hepatic abscess with enteric pathogens
  - Colo-cutaneous fistula
  - Inflammation/necrosis of perineum & genitalia
    - Complex anal fistula
    - Supralevator abscess
    - Fournier's gangrene
    - Subcutaneous emphysema of abd wall and flank/buttock

- Physical Exam:
  - Positive psoas sign & obturator signs can be present
  - Retroperitoneal and pelvic inflammation

- Role of endoscopy
  - Use extreme caution if acute diverticulitis is suspected
    - Danger of perforation and/or spread of infection
    - Less likely to get a complete colonoscopy
  - Only for urgent valid indication i.e diagnostic dilema
- Role of Contrast enema
  - To evaluate the lumen if LBO is suspected
  - Possible stent placement
  - Needs a valid indication
  - NEVER do a barium enema

- At emergent laparotomy for acute diverticulitis, significant inflammation of the sigmoid colon and the surrounding areas are noted. No definite tissue planes can be identified. What do you want to do?
- At elective laparotomy for sigmoid resection for diverticulitis, significant inflammation of the sigmoid colon and the surrounding areas are noted. No definite tissue planes can be identified. What do you want to do?

- During Hartmann's take-down, identifying the rectal stump is difficult. What 'tricks' could have been employed while performing Hartmann's?
  - Try to leave a long rectal stump (may be the distal sigmoid also, if not inflamed)
  - Avoid entering the presacral space
  - Try not to divide the superior rectal artery
  - Tack the rectal stump to the sacral promontory

Essentially try to do a limited resection ('perforectomy') Remove the rest of the sigmoid during 2<sup>nd</sup> surgery

- Timing of elective surgery for complicated diverticulitis
- What should be the proximal level of resection?

• What should be the distal level of resection?

• How do you repair a colo-vesical fistula?

• Role of ureteric stents

• Role of primary anastomosis in an acute setting

Management of left ureteric obstruction

Management of anastomotic leak

#### **DIVERTICULAR DISEASE**

#### Management algorithm for diverticulitis

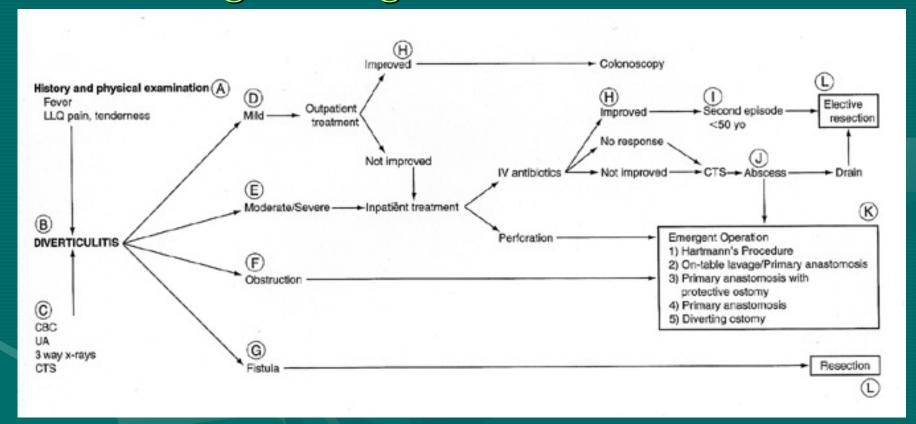

#### Addendum to the algorithm

• The emergency operation done is the Hartmann's procedure. The other choices are done only in selected patients.