


---

---

---

---

---

---




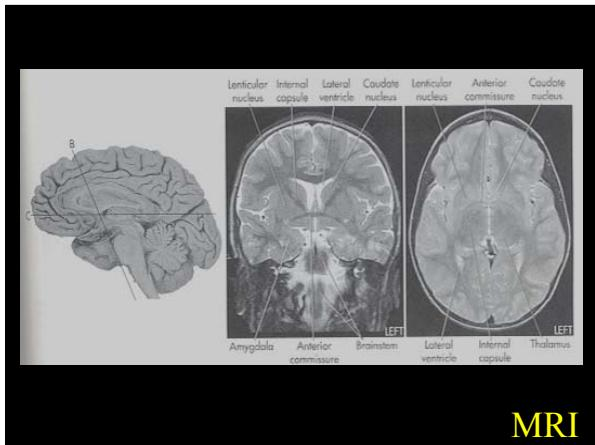

---

---

---

---

---

---




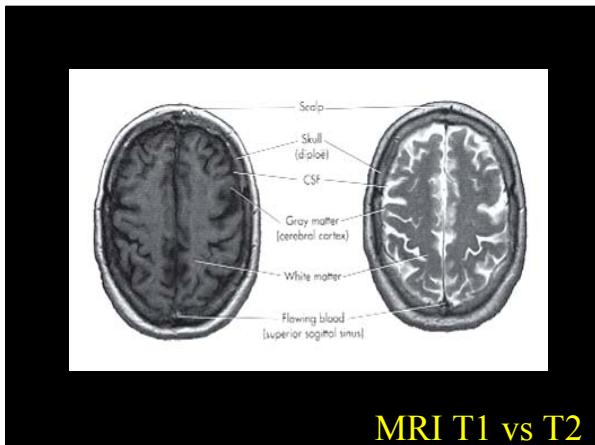

---

---

---

---

---

---



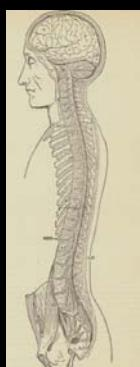

MRI Spinal Cord

---

---

---

---

---

---



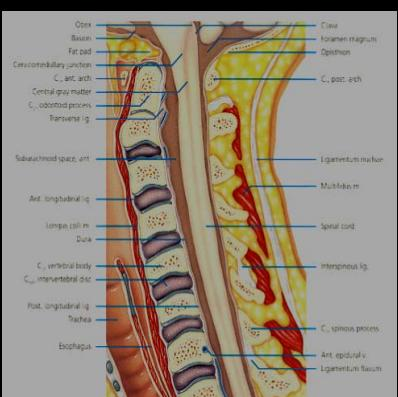

Cervical spine  
Diagram

---

---

---

---

---

---



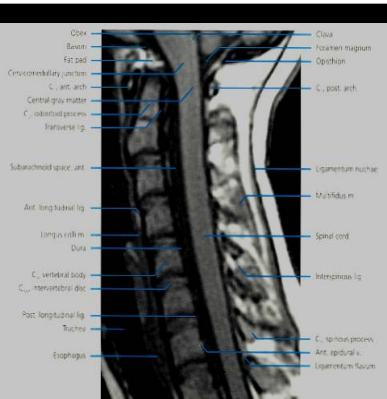

Cervical Spine  
MRI

---

---

---

---

---

---



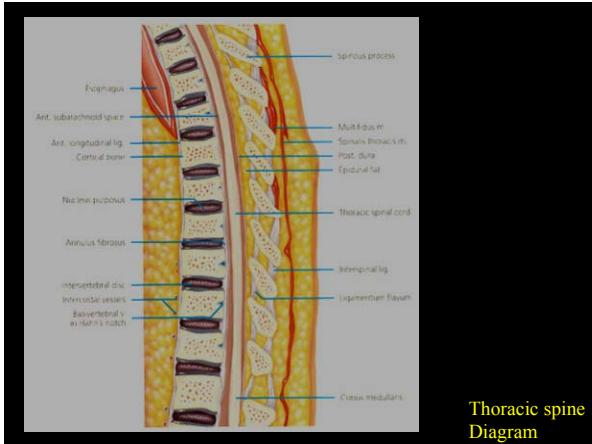

## Thoracic spine Diagram



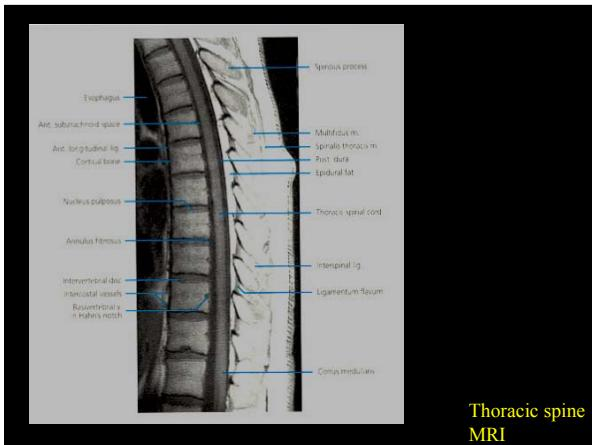

Thoracic spine  
MRI



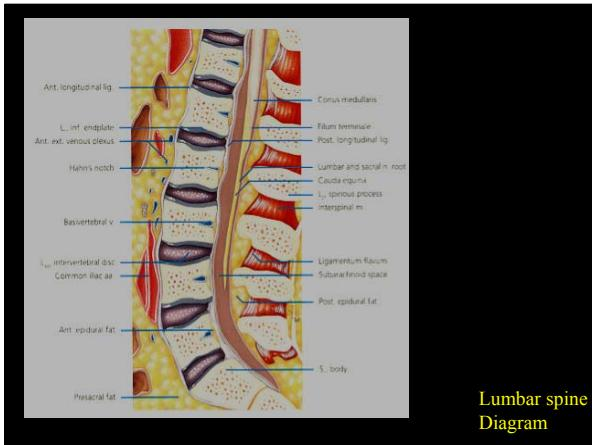

## Lumbar spine Diagram



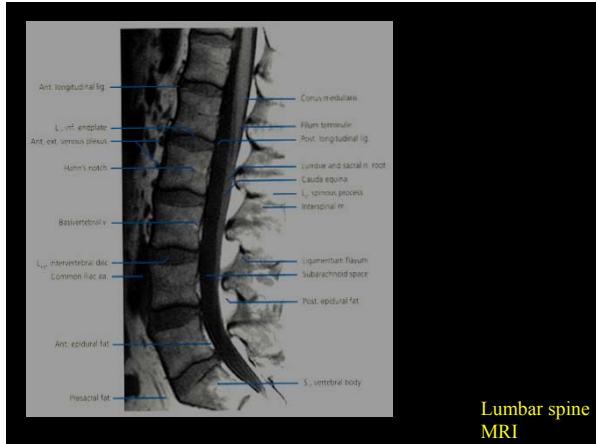

Lumbar spine  
MRI

---



---



---



---



---



---



---



---



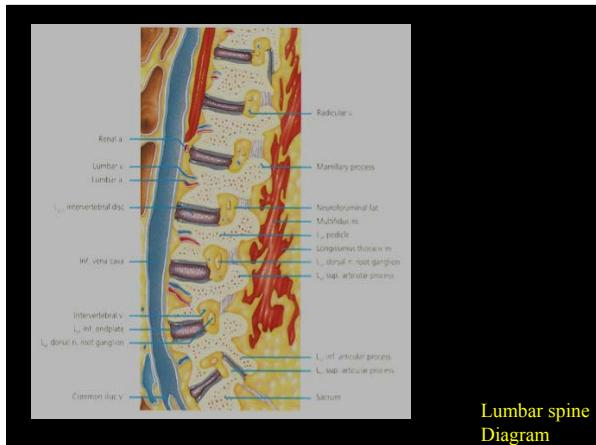

Lumbar spine  
Diagram

---



---



---



---



---



---



---



---



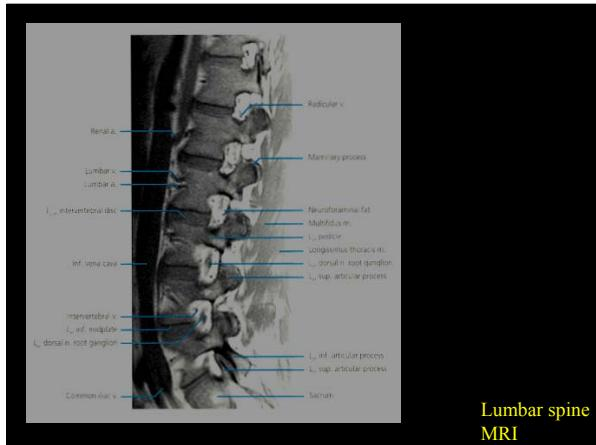

Lumbar spine  
MRI

---



---



---



---



---



---



---



---



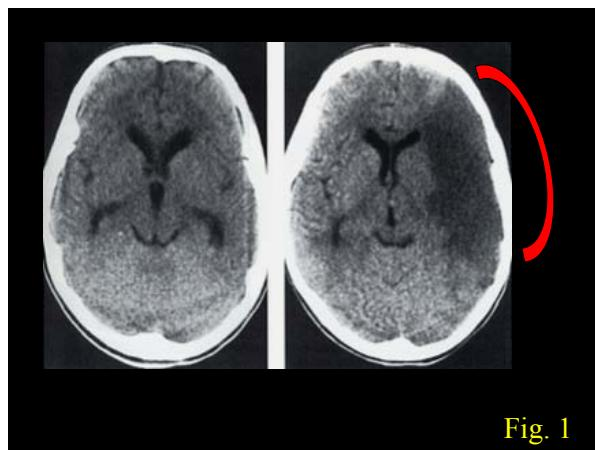

Fig. 1

---

---

---

---

---

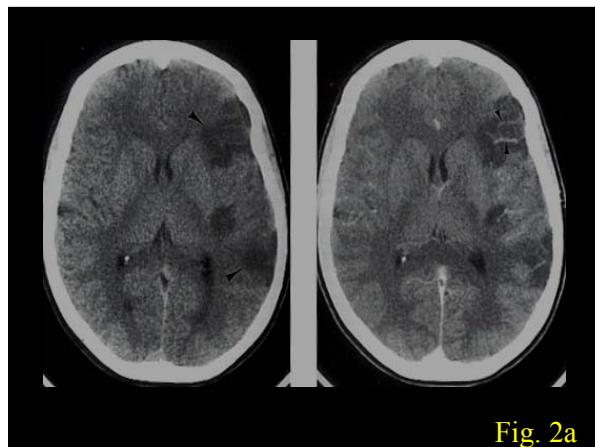

Fig. 2a

---

---

---

---

---

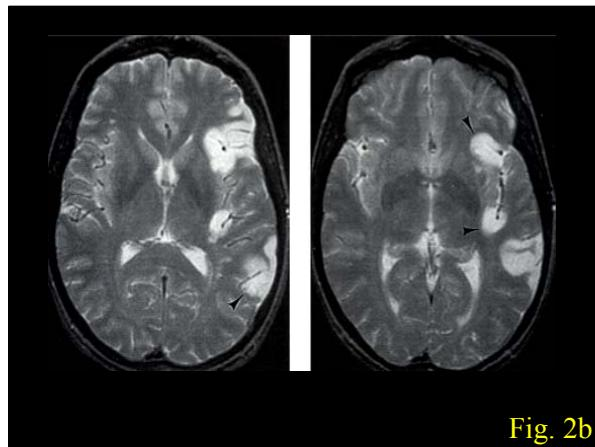

Fig. 2b

---

---

---

---

---

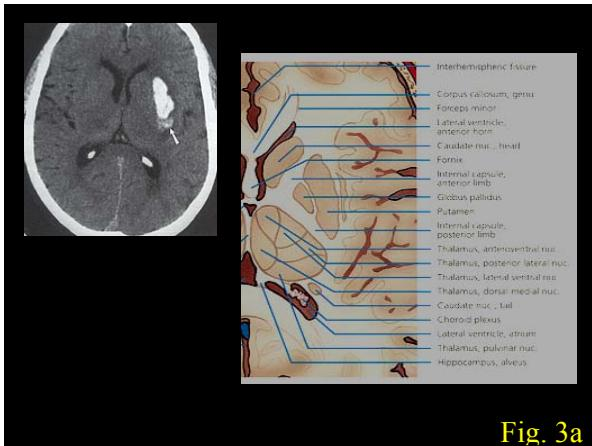

Fig. 3a

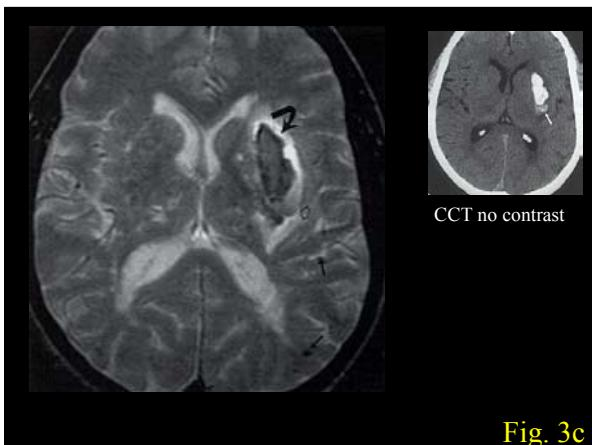

Fig. 3c

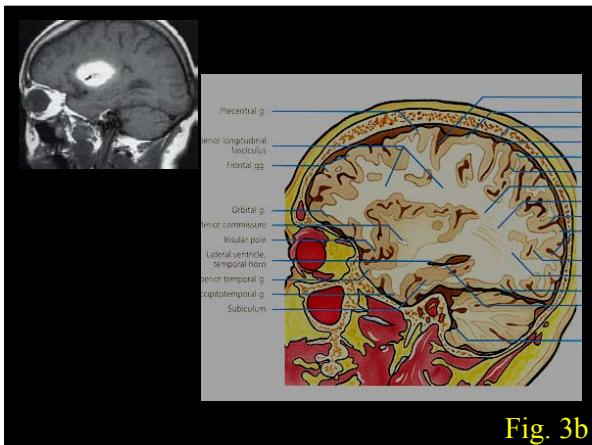

Fig. 3b



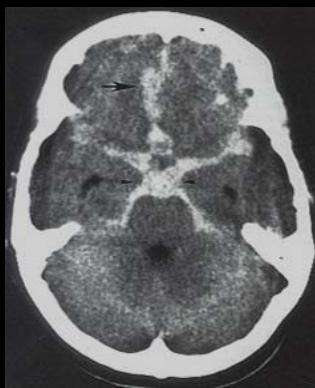

Fig. 4a

---

---

---

---

---

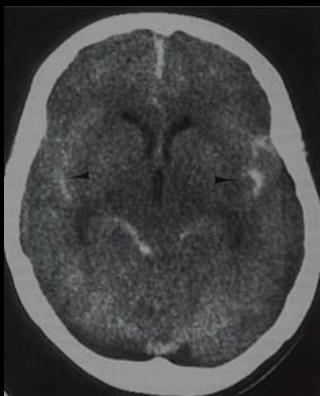

Fig. 4b

---

---

---

---

---



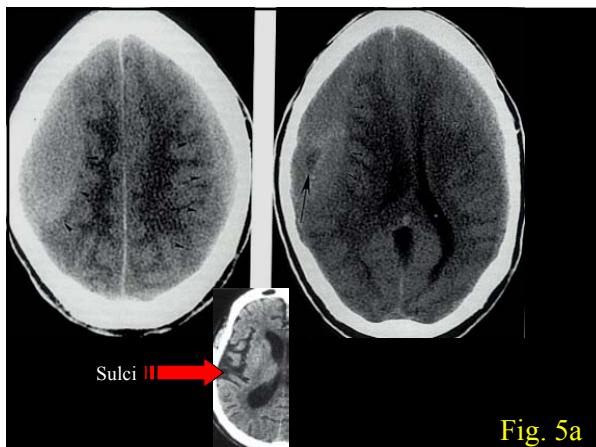

Fig. 5a

---

---

---

---

---

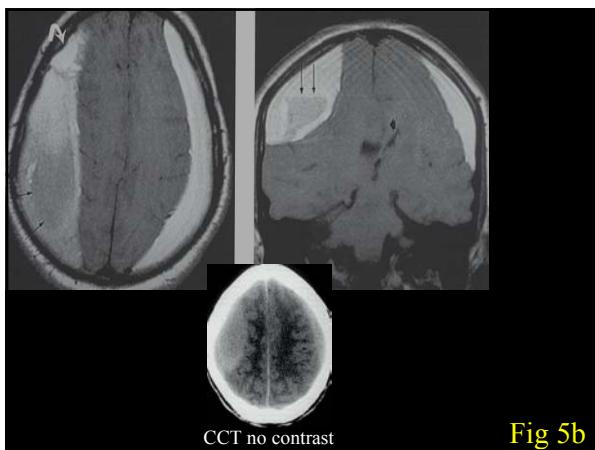

Fig 5b

---

---

---

---

---

---



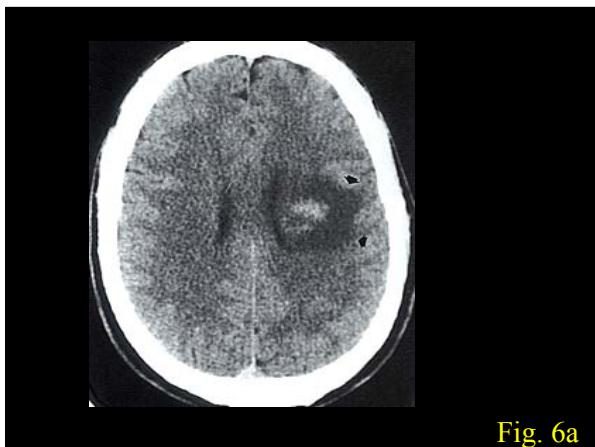

Fig. 6a

---

---

---

---

---

---

---

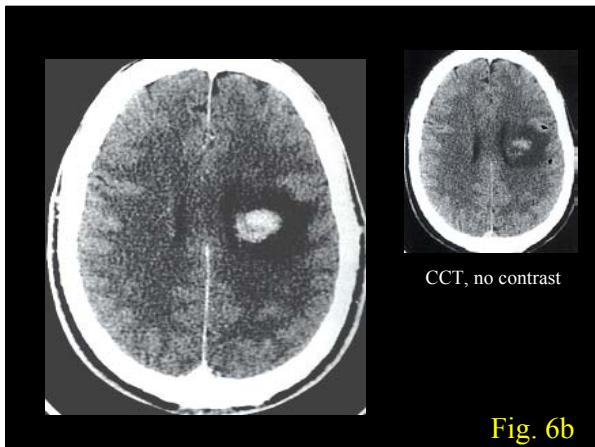

Fig. 6b

---

---

---

---

---

---

---

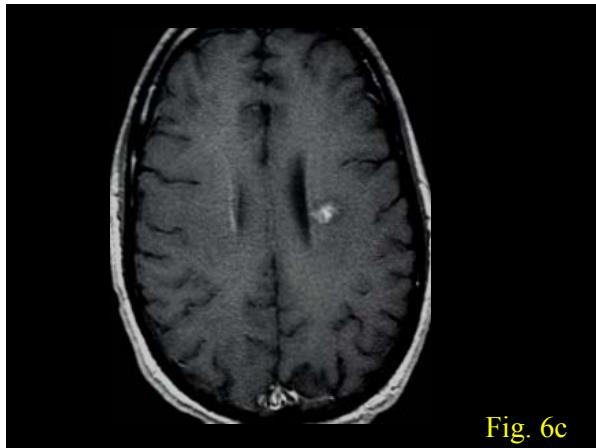

Fig. 6c

---

---

---

---

---



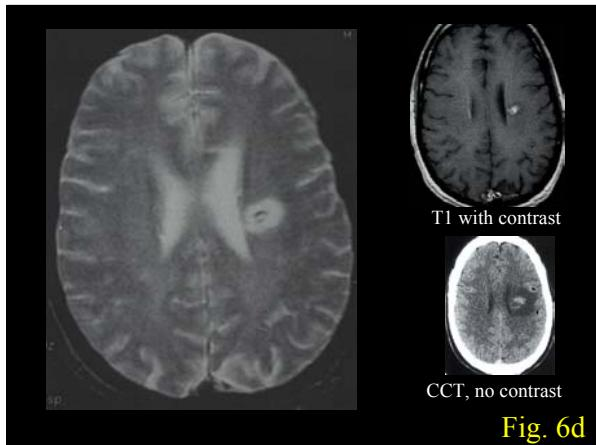

T1 with contrast  
CCT, no contrast

Fig. 6d

---

---

---

---

---

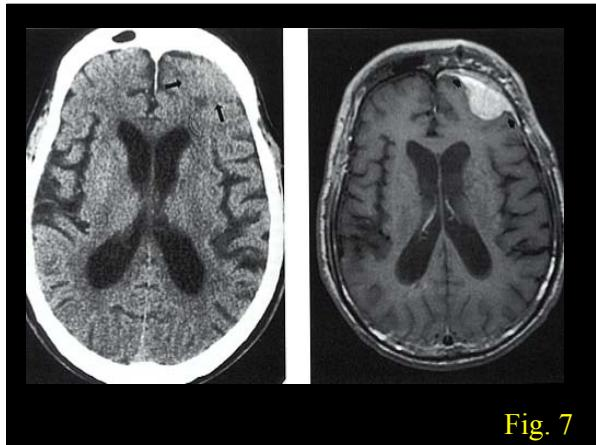

Fig. 7

---

---

---

---

---



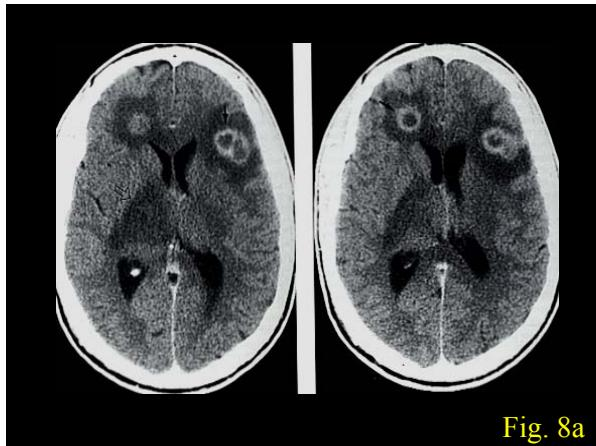

Fig. 8a

---

---

---

---

---

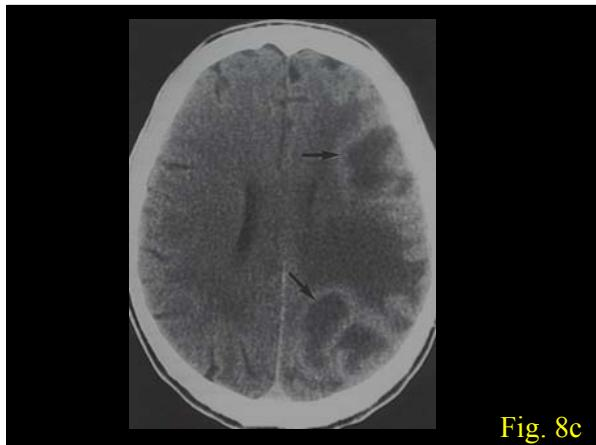

Fig. 8c

---

---

---

---

---

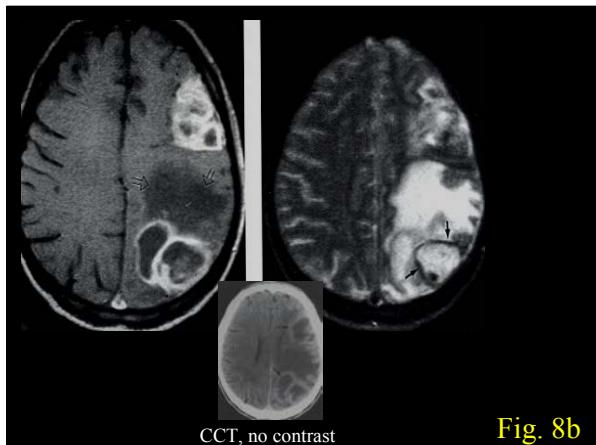

Fig. 8b

---

---

---

---

---



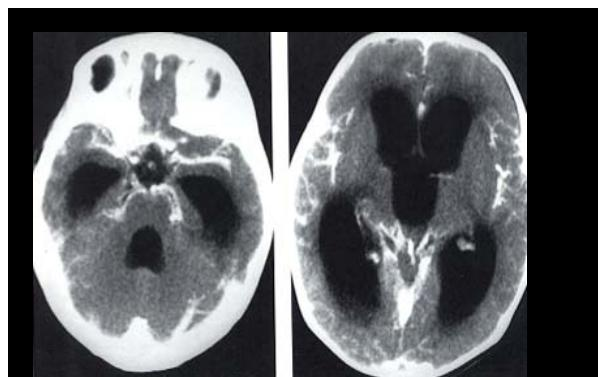

5 yo child, s/p bacterial meningitis

Fig. 9

---

---

---

---

---

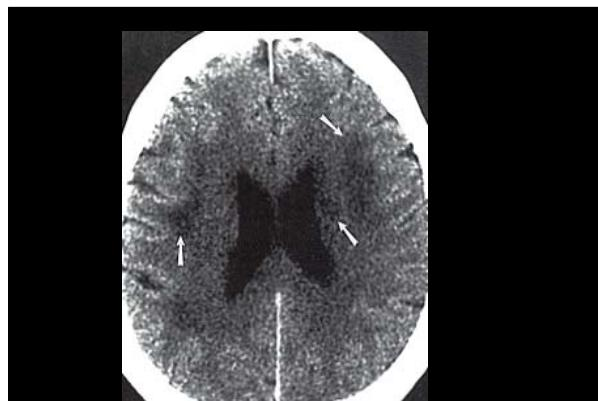

Fig. 10a

---

---

---

---

---



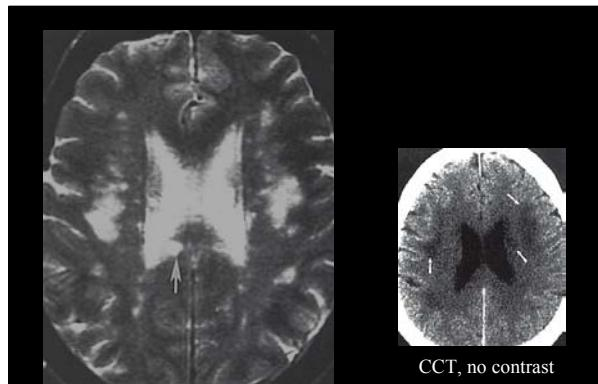

CCT, no contrast

Fig. 10b

---

---

---

---

---



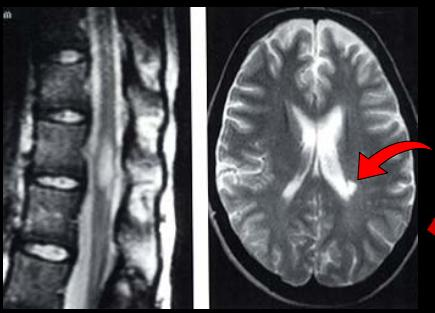

45 yo man, progressive spastic paraparesis, one abnormal focus on brain MRI (eventually diagnosed with multiple sclerosis)

"Extra"

---

---

---

---

---

---

---

---

---

---

---

---

---



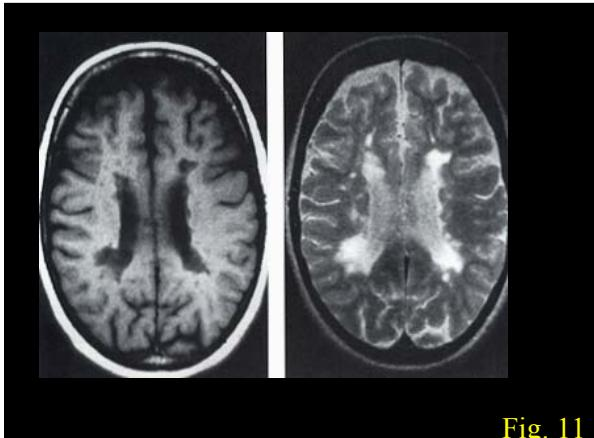

Fig. 11